Male reproductive system

Testis





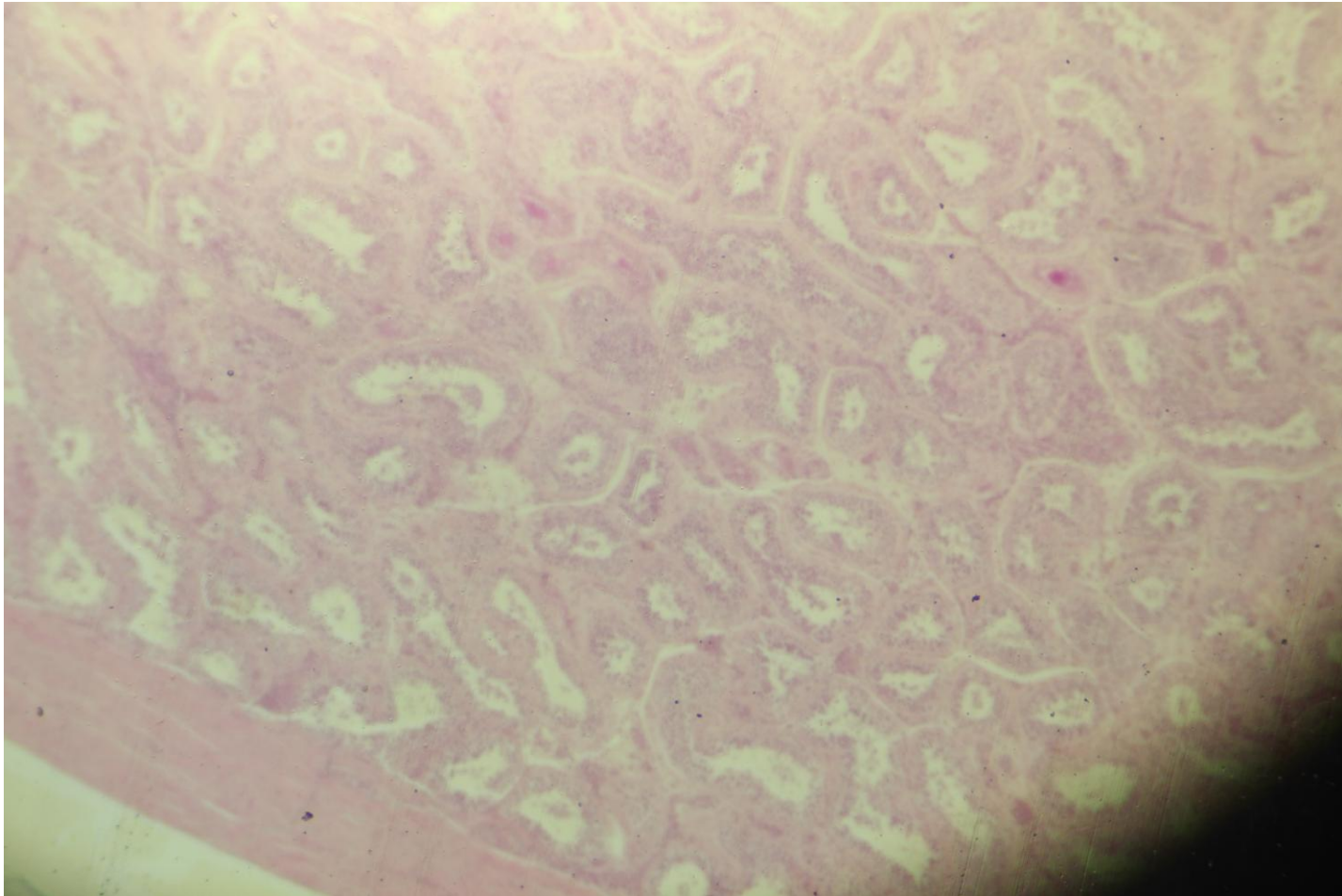

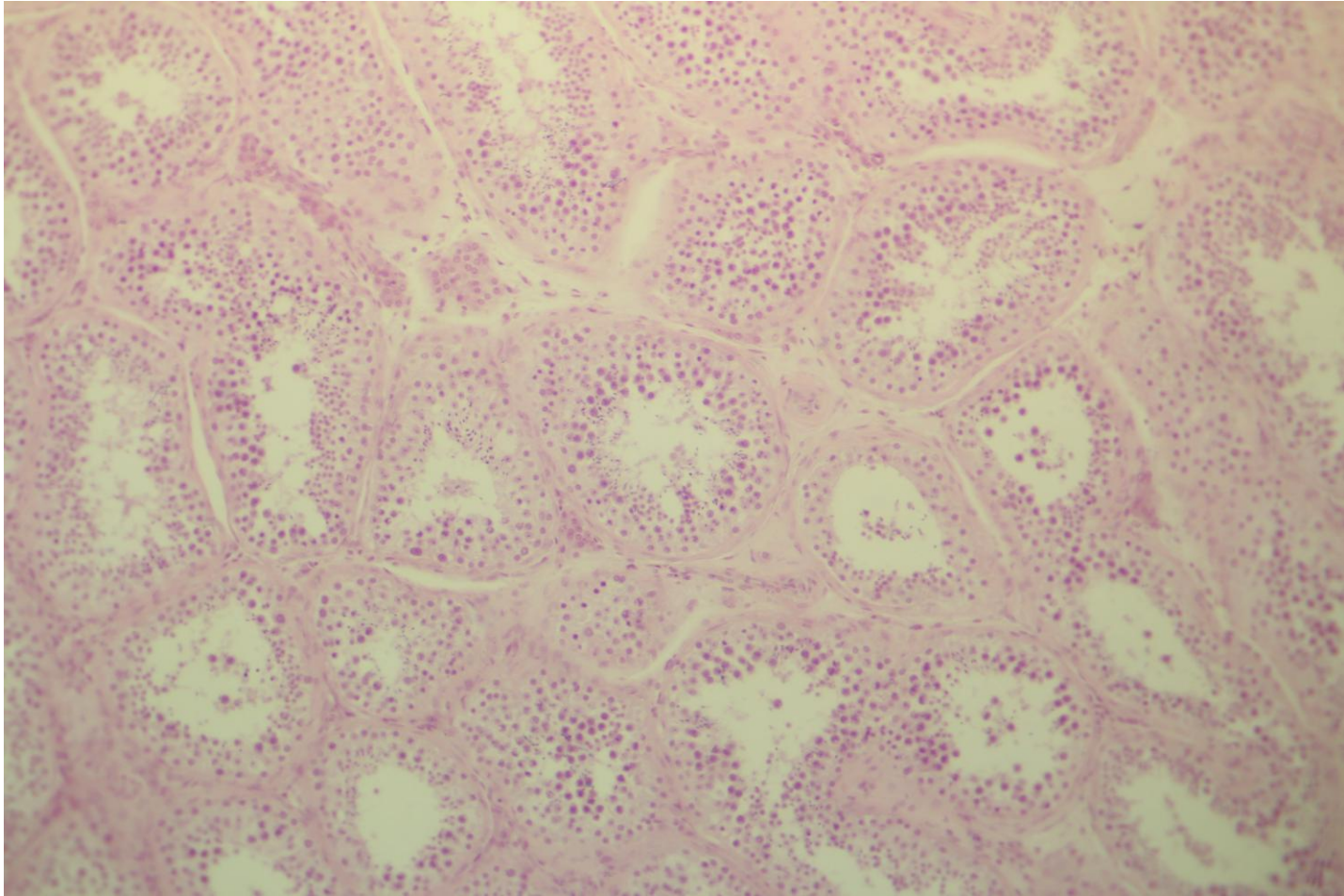

Seminiferous tubule



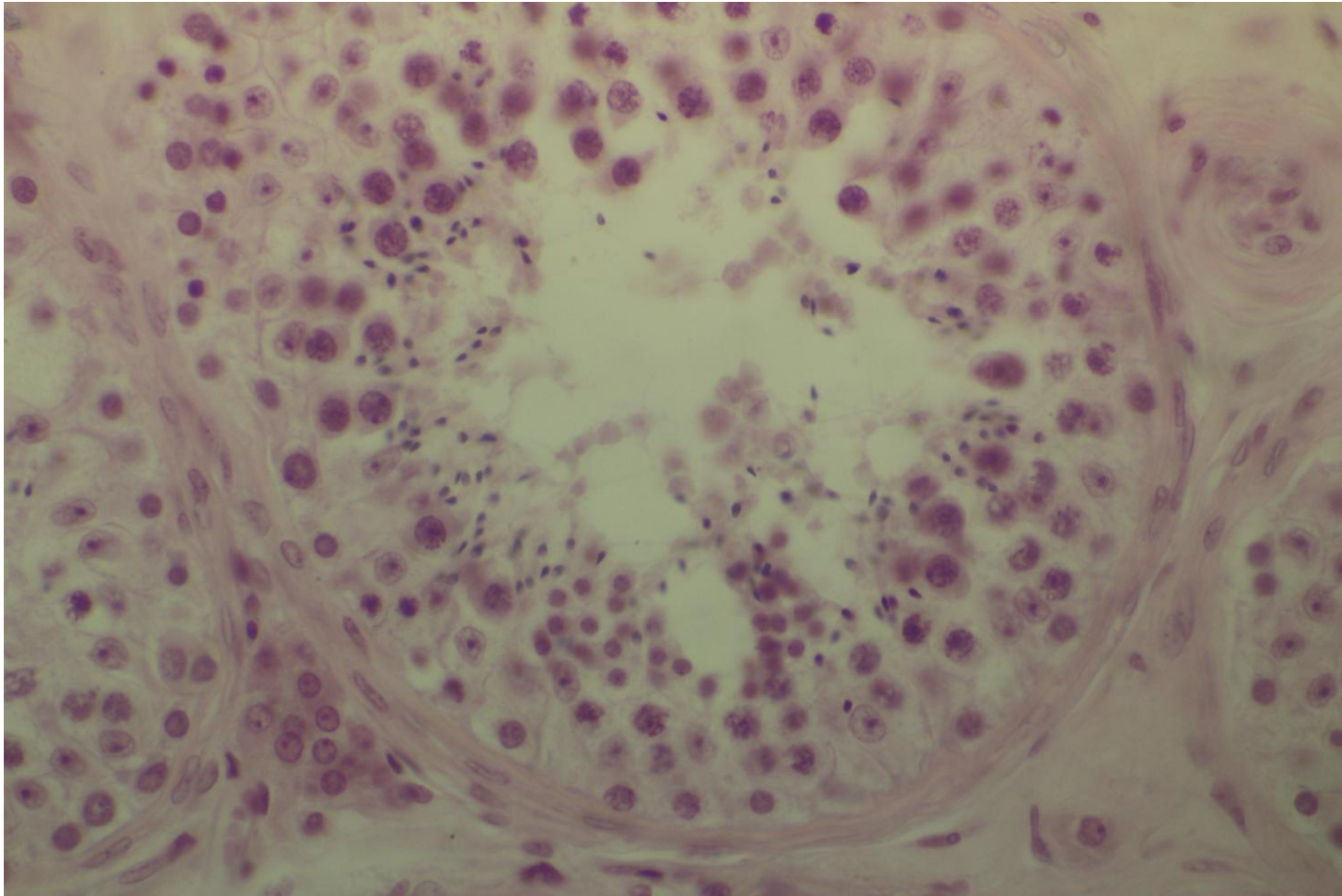

Seminiferous tubules: SC-Sertoli cell, SC-primary spermatocyte, IC-Interstitialcells, and SP-sperms



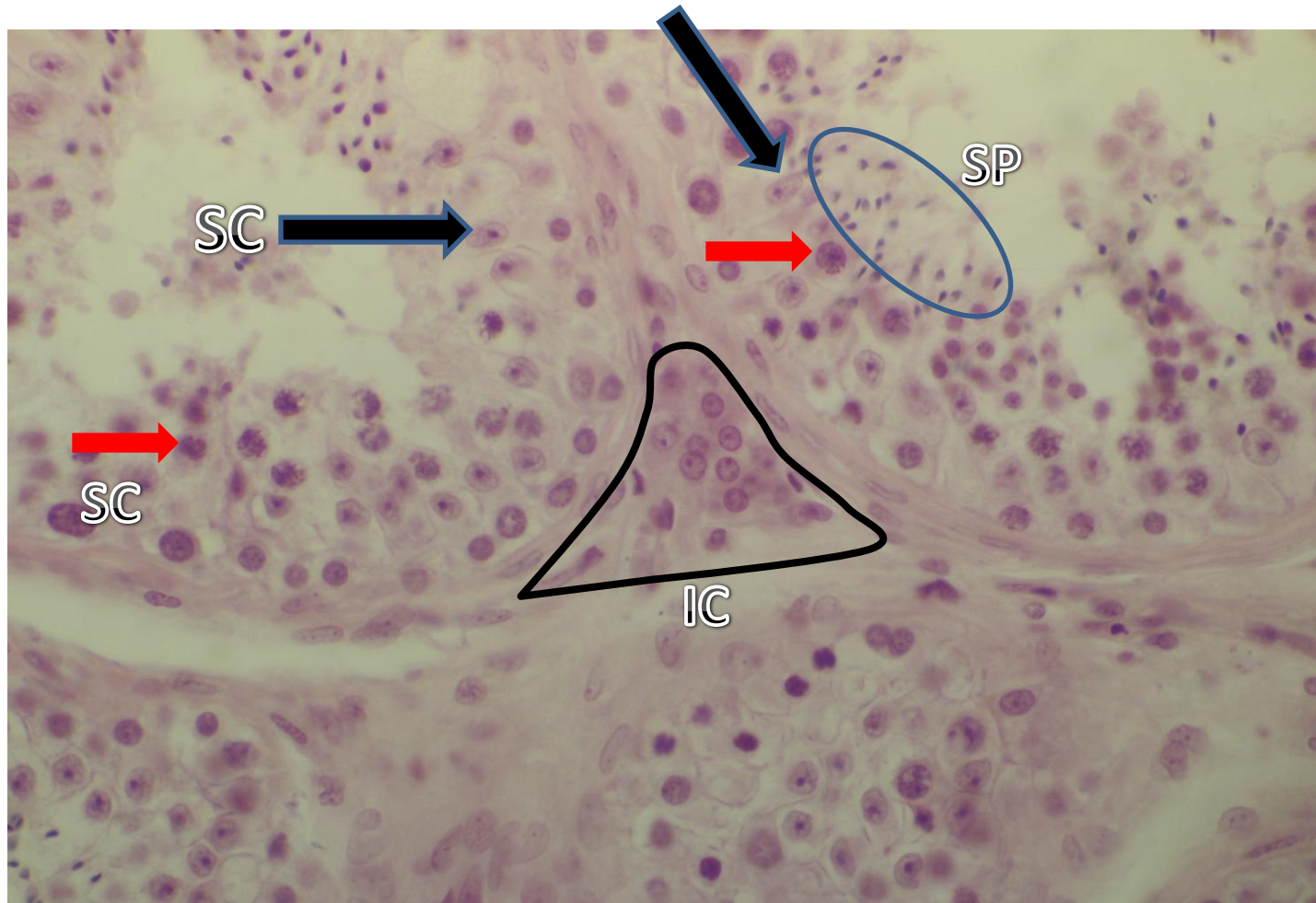

Interstitial tissue



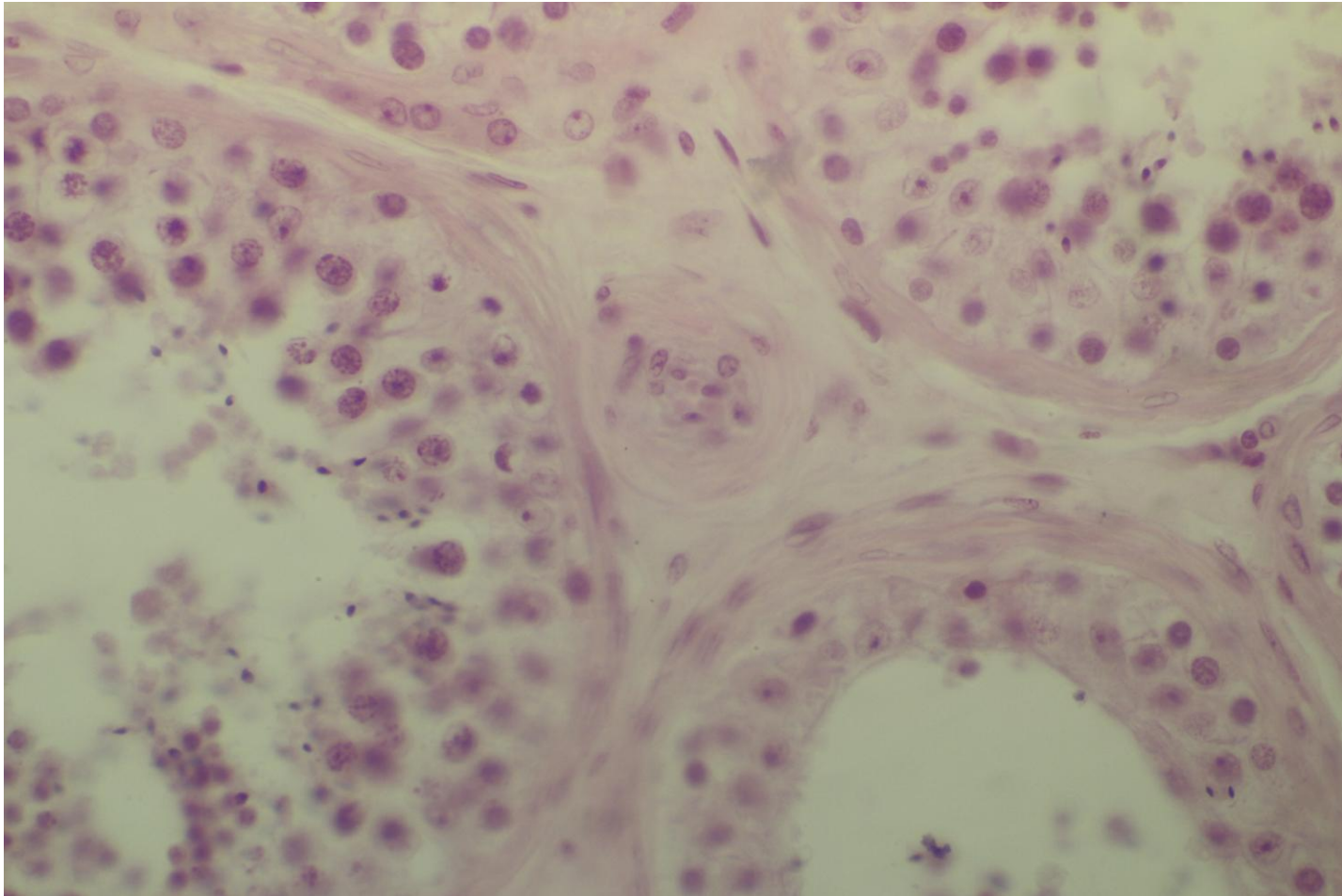

Interstitial cells (Leydig's cells)



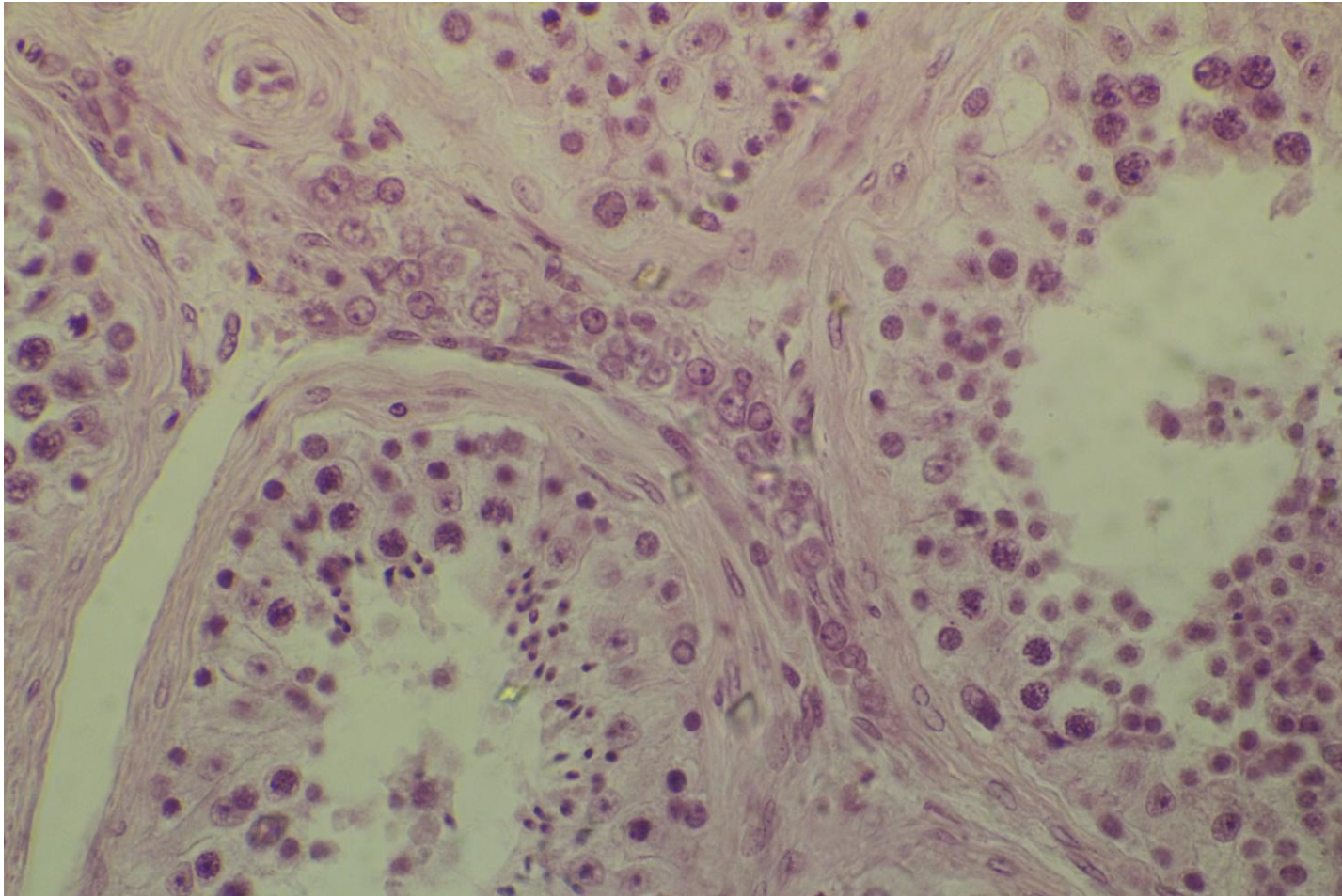

Seminiferous epithelium: SC-Sertoli cell, SG-Spermatogonia



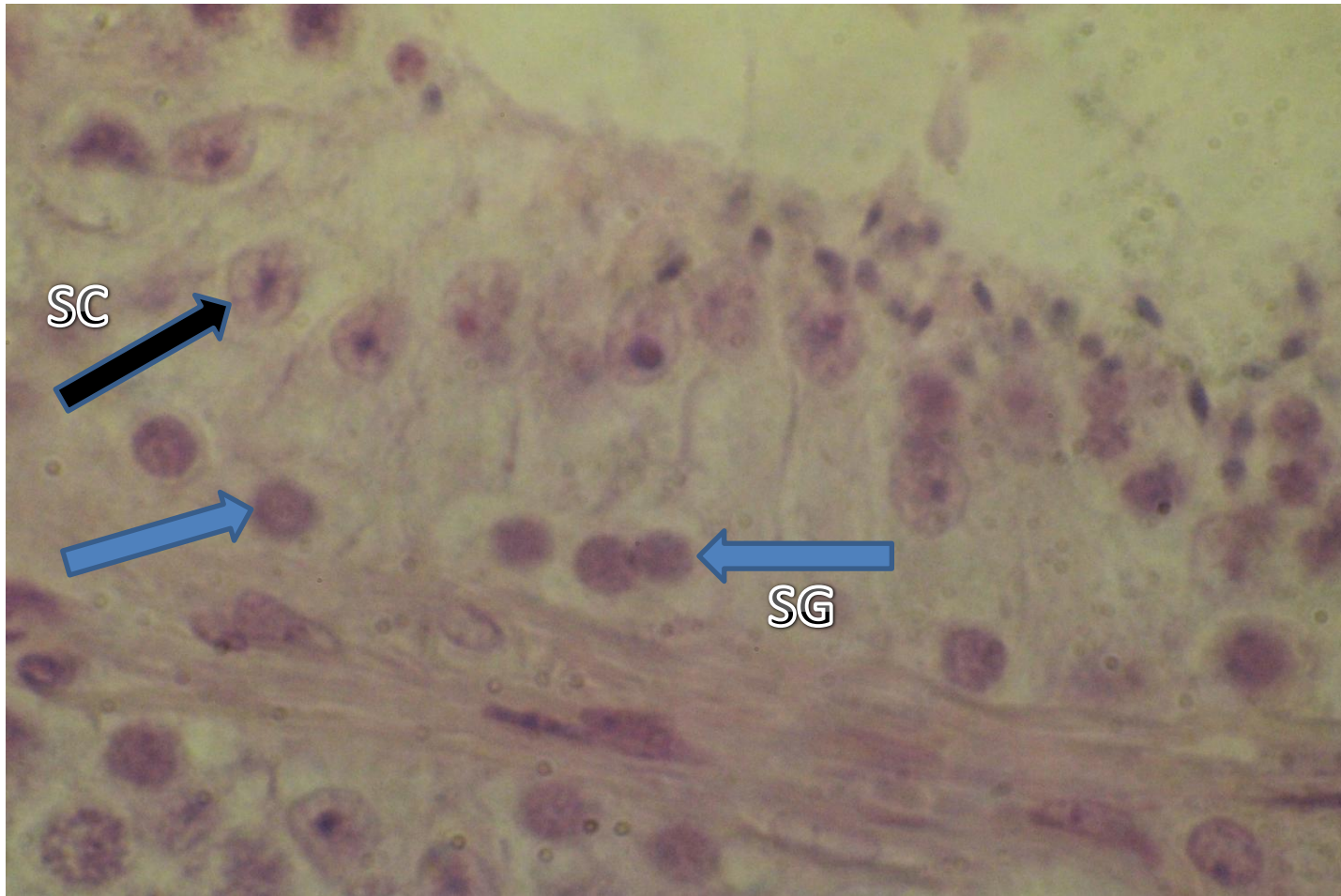

Rete testis

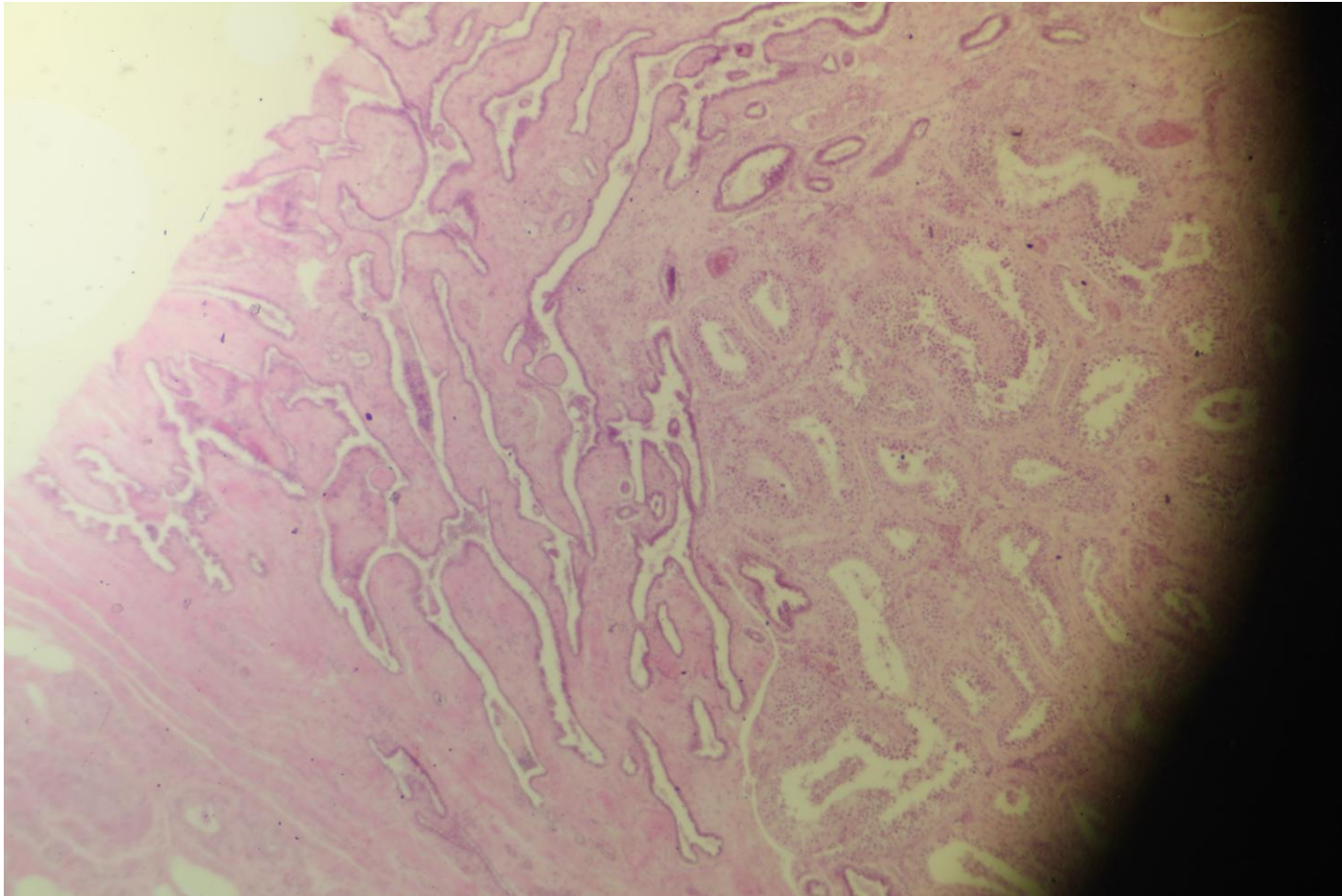

Rete testis



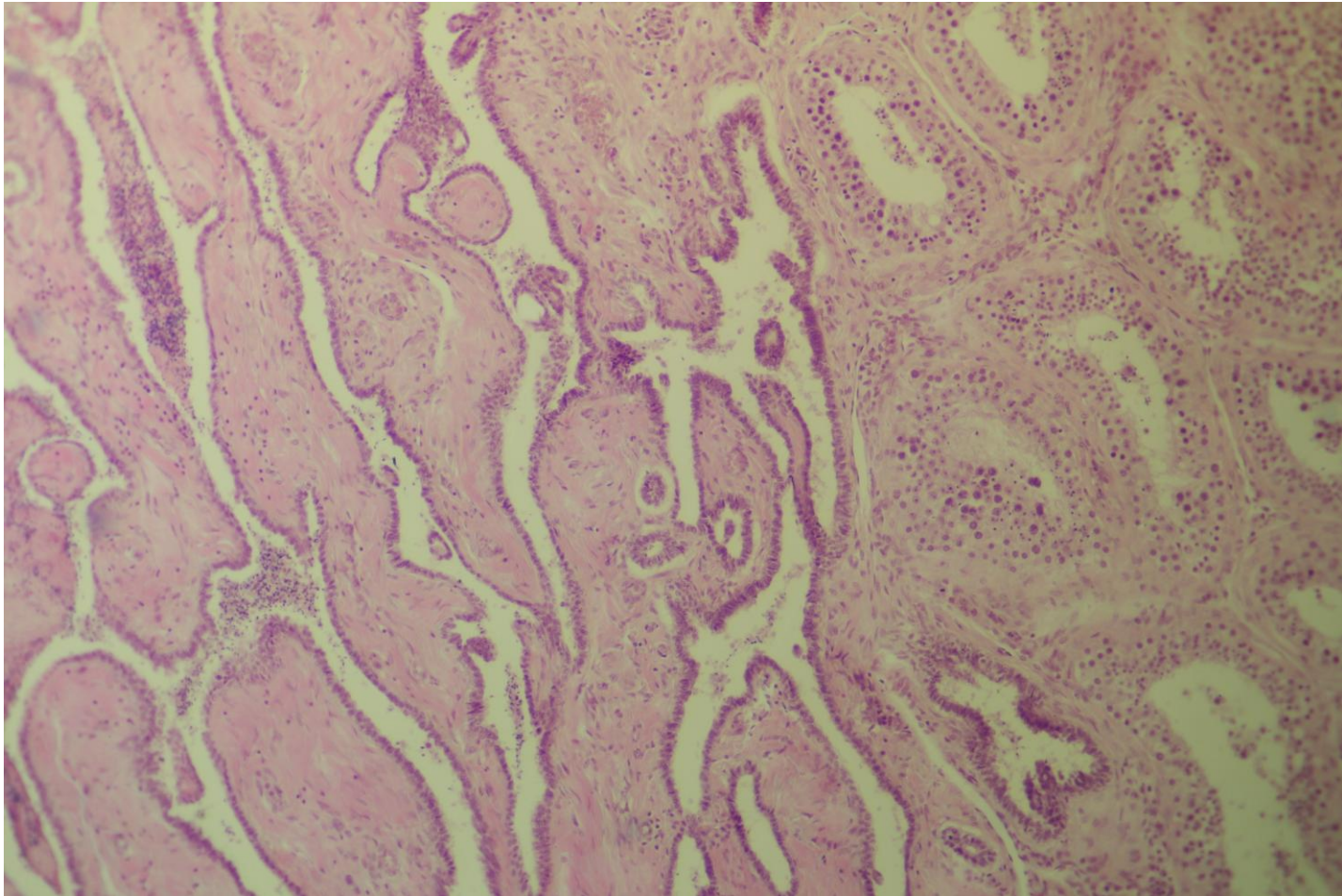

Epididymis

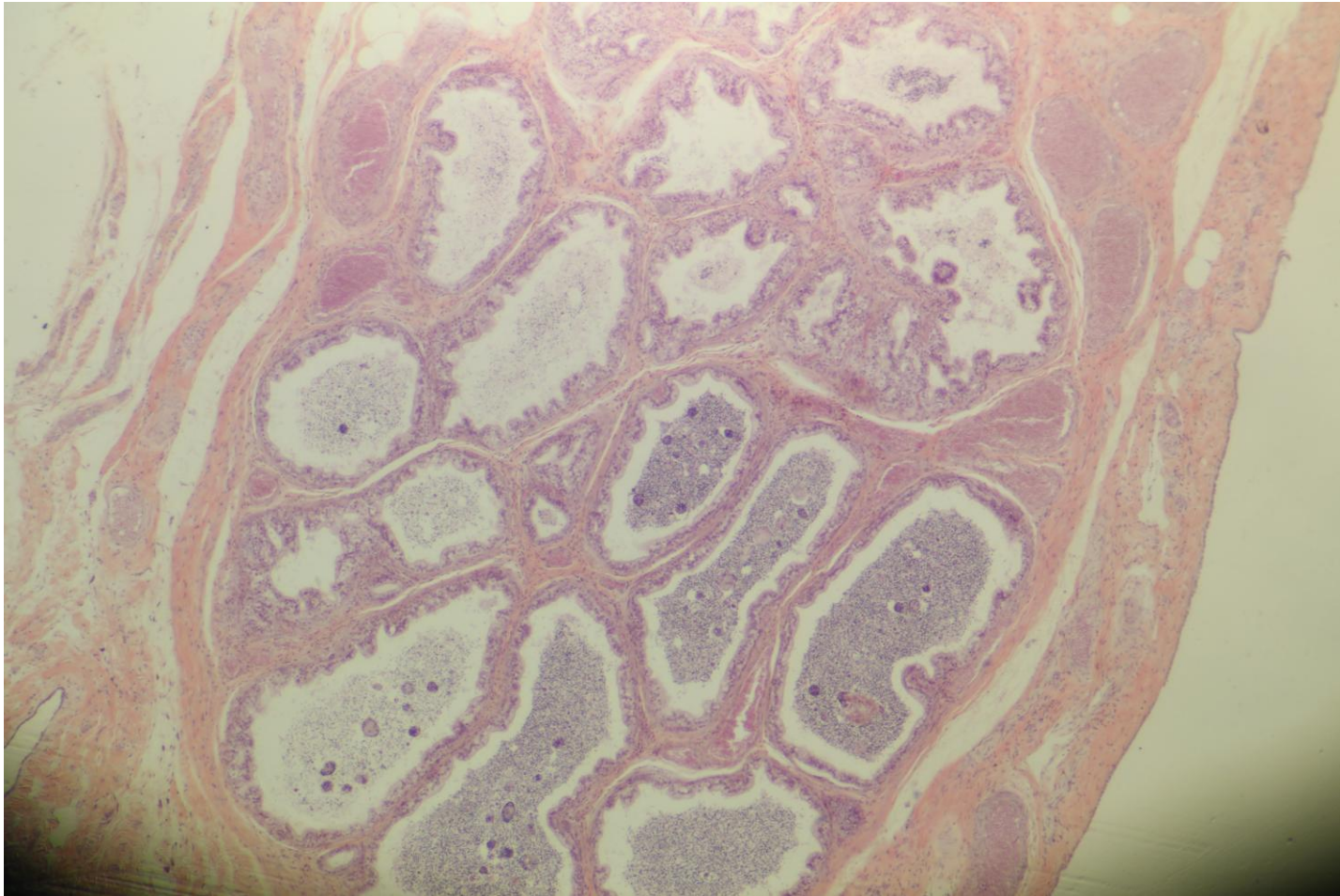

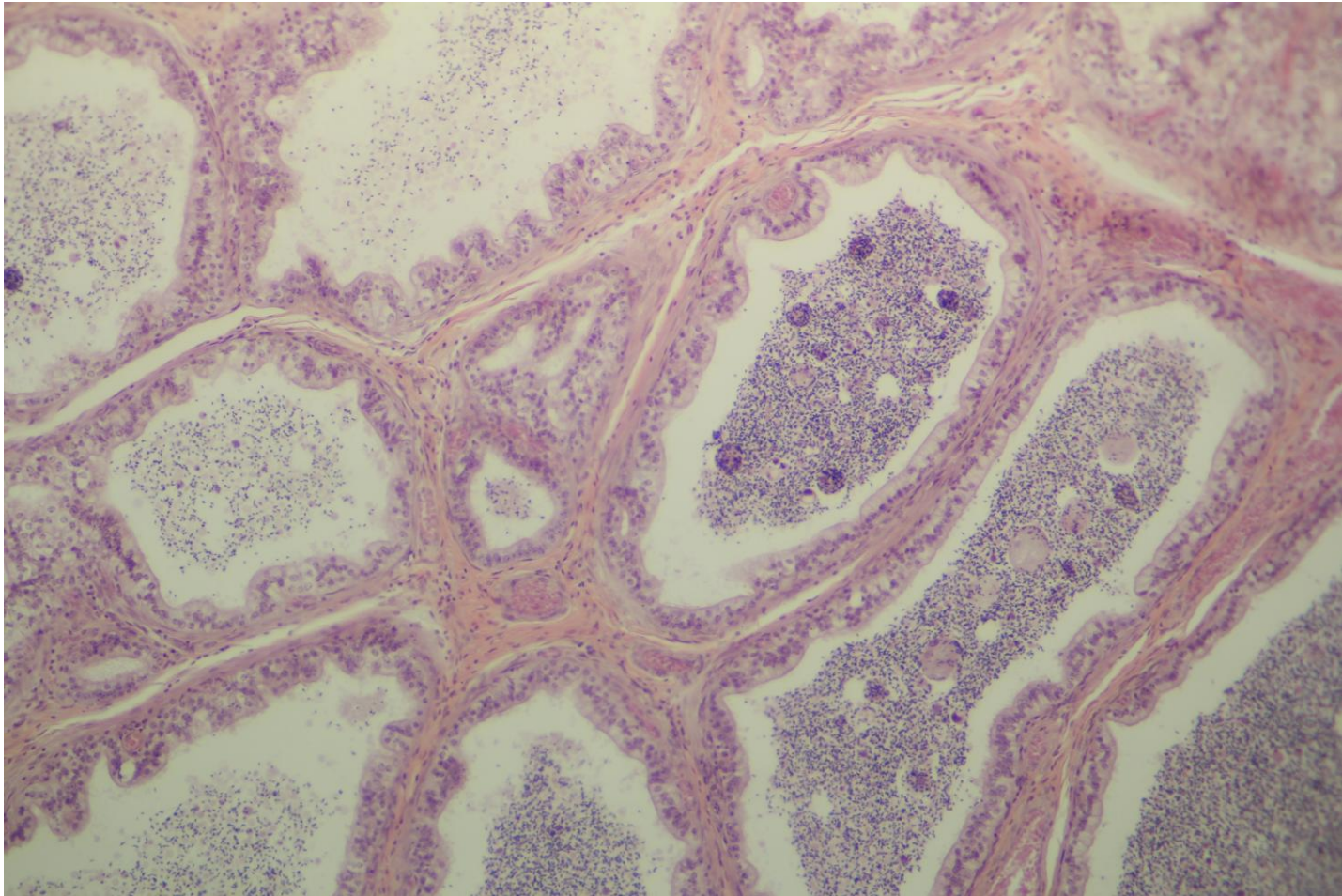

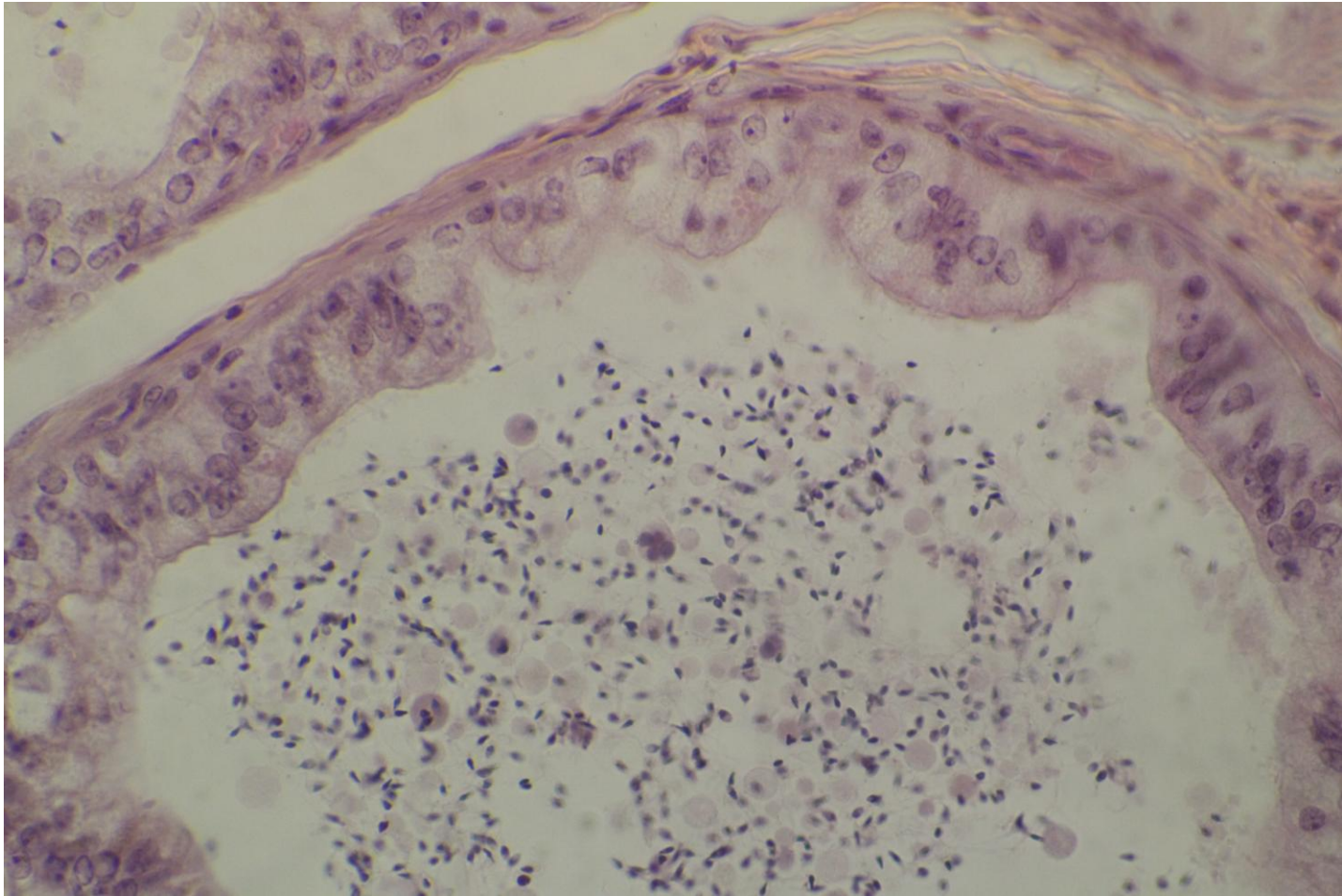

Seminal vesicle: G-Glandular tissue, S-Stroma

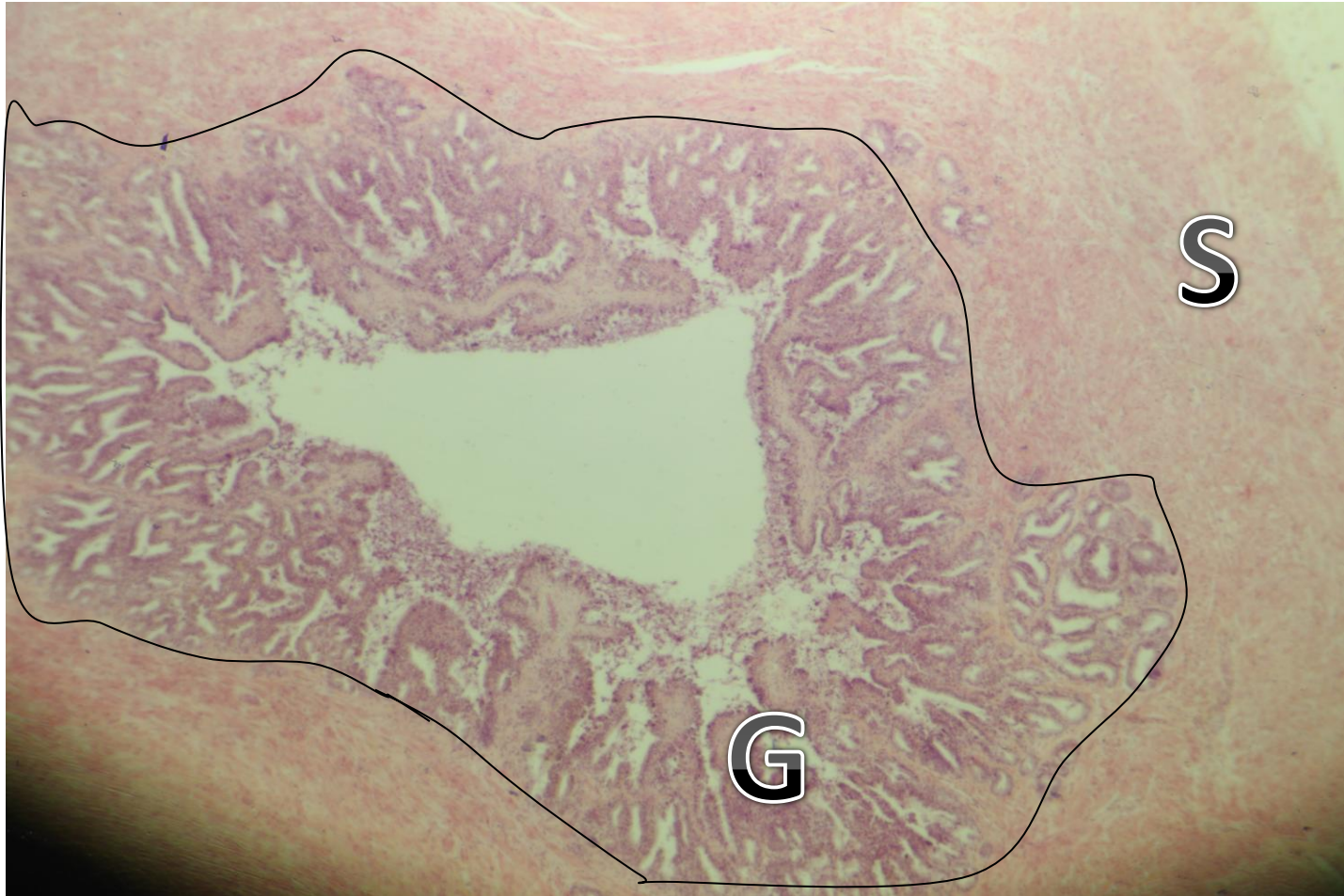

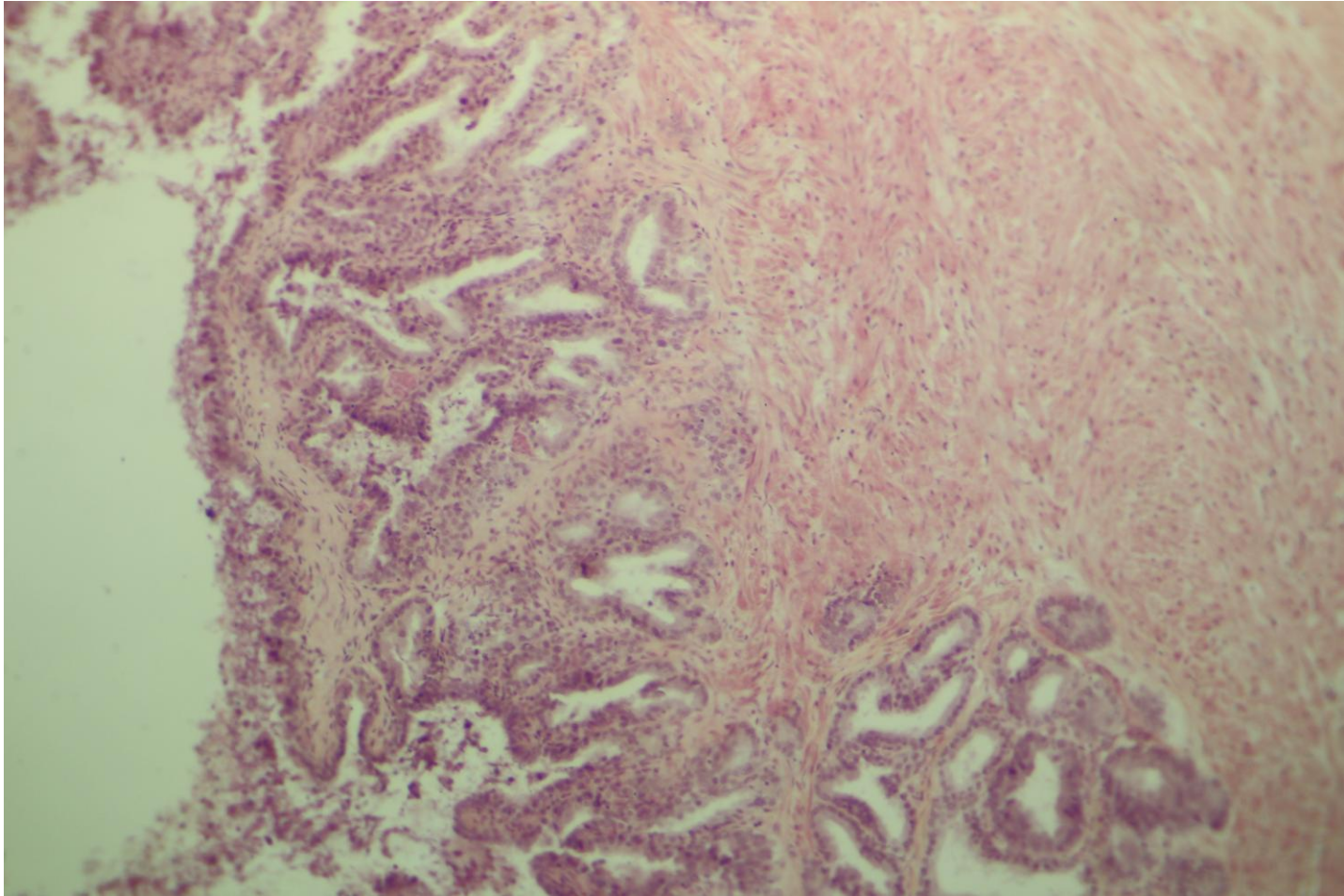

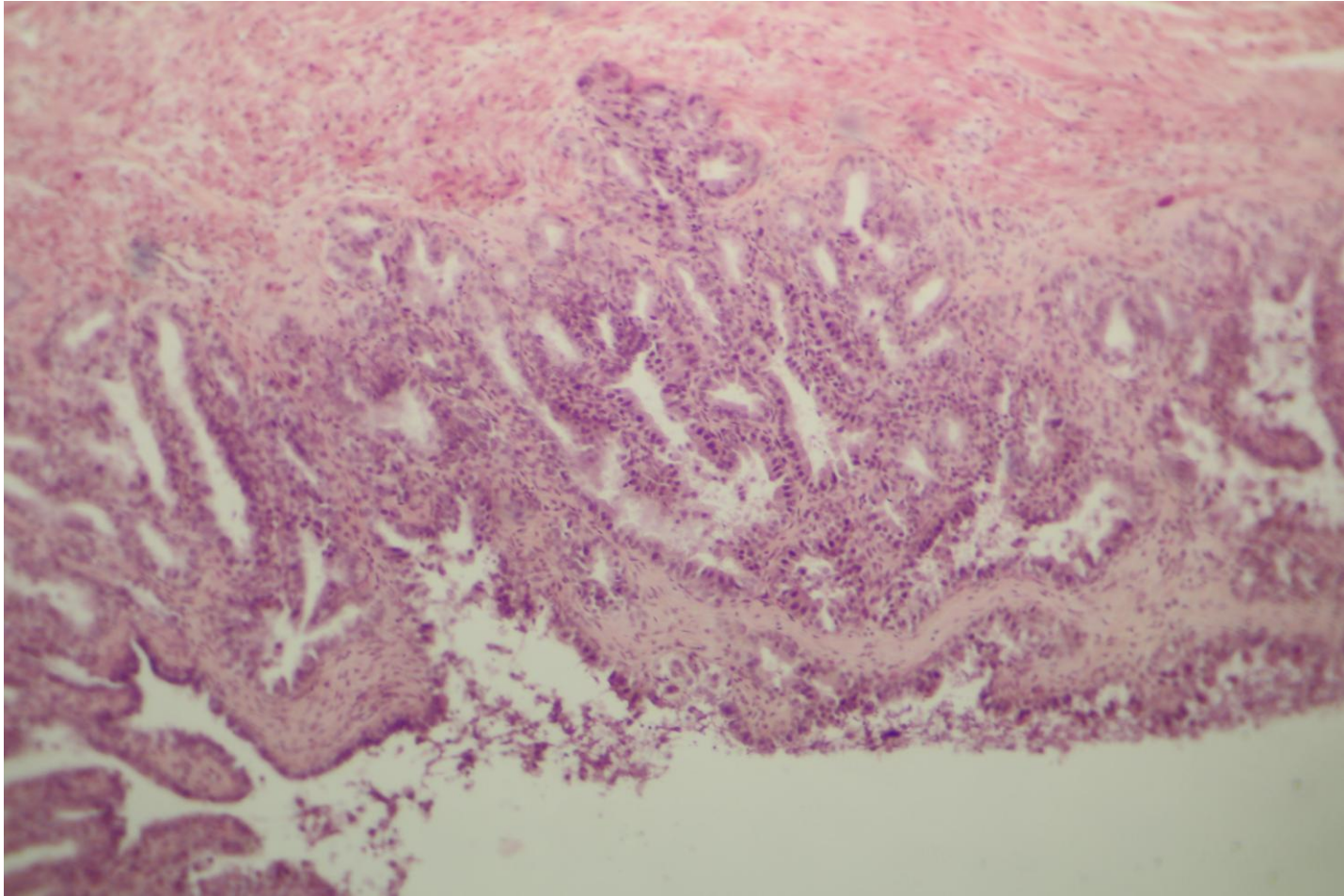

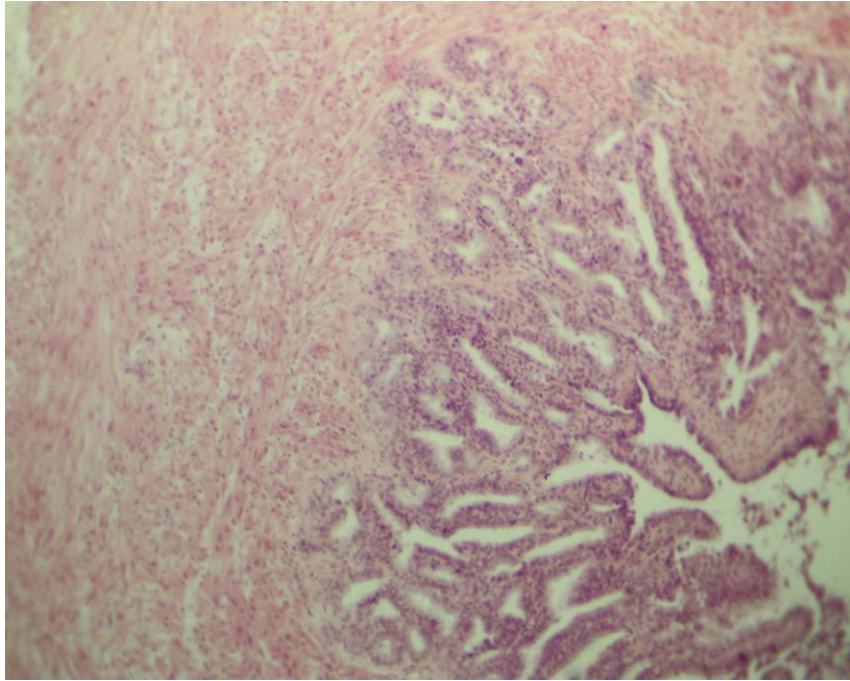

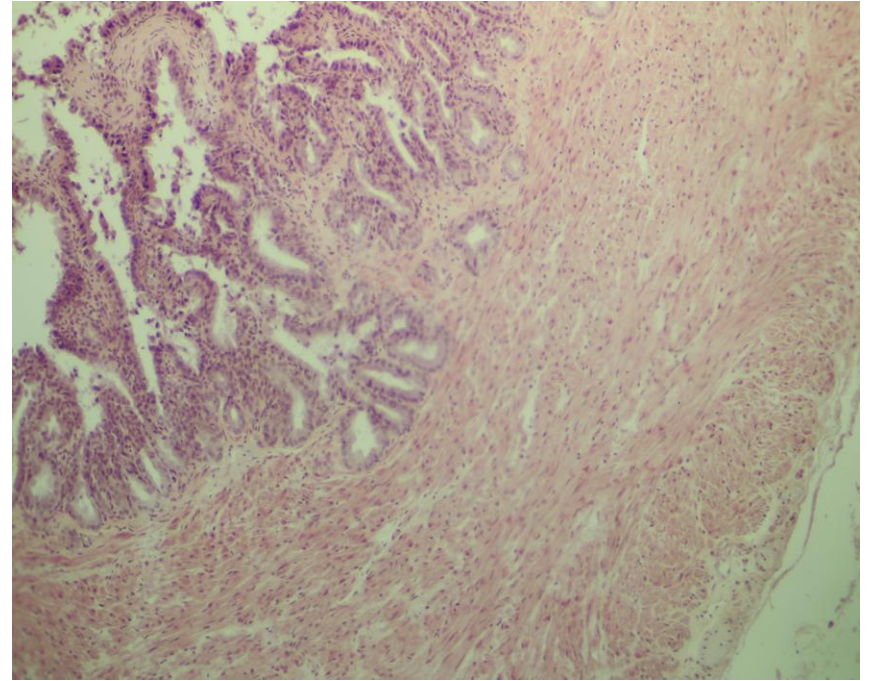

Prostate, glandular tissue



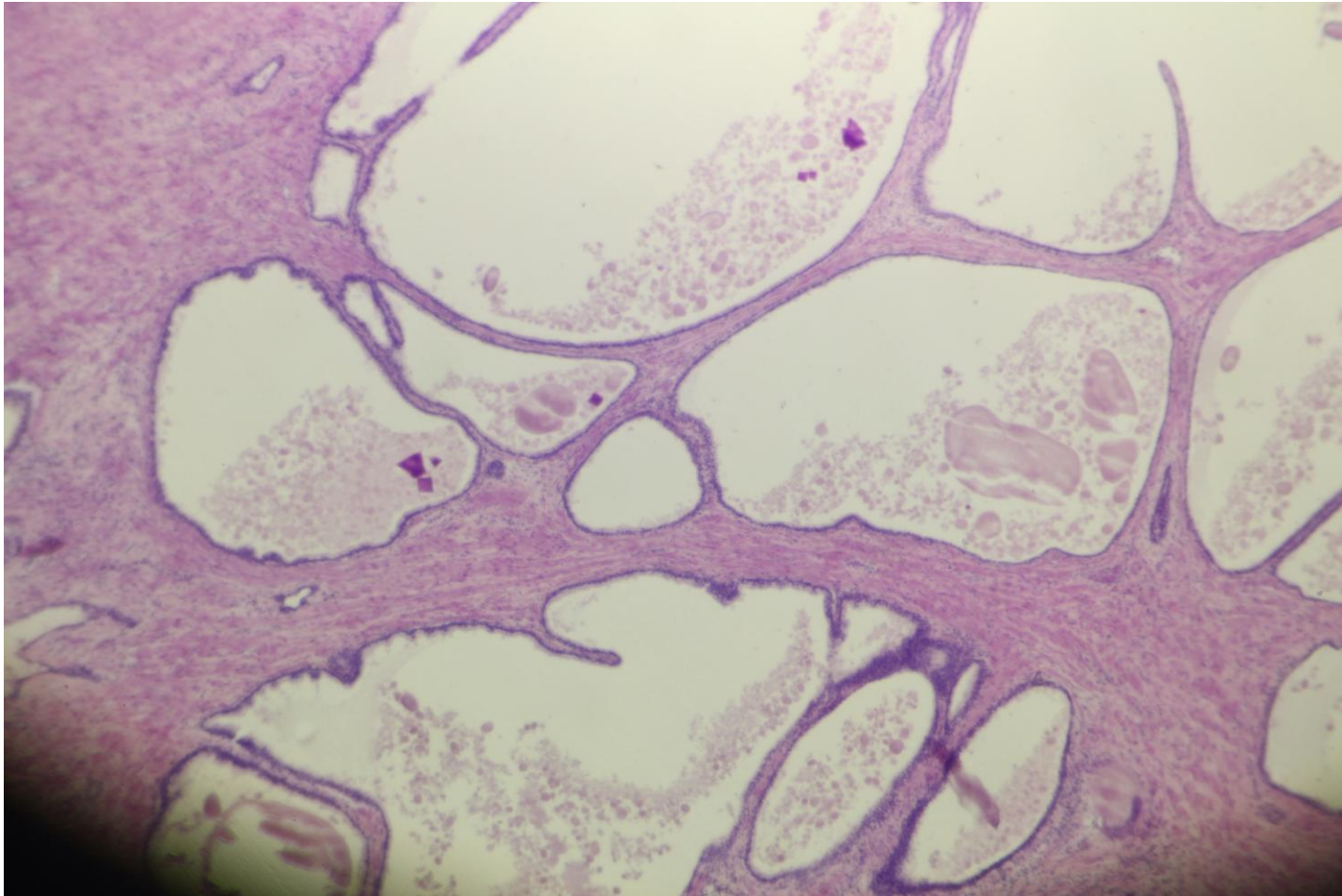

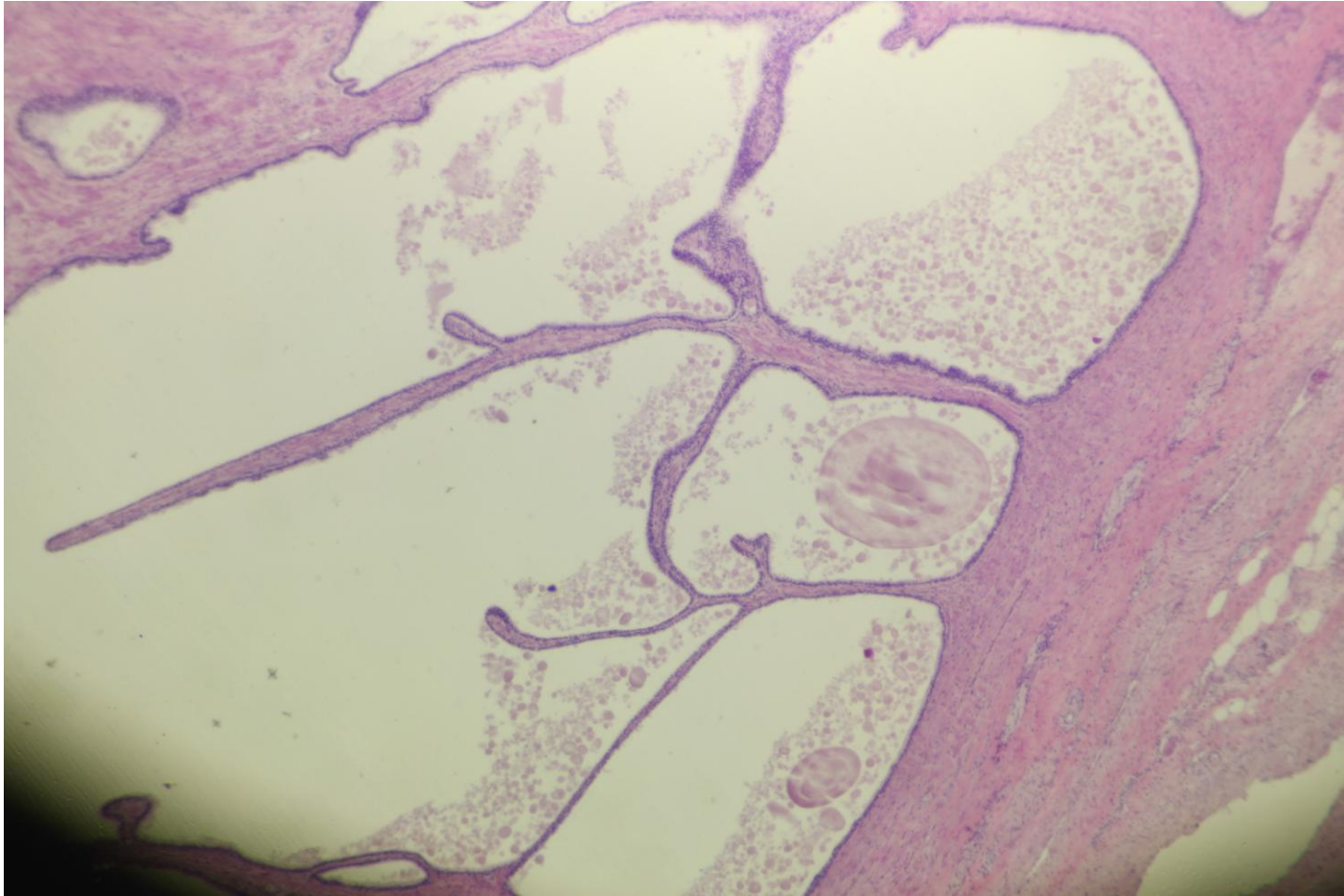

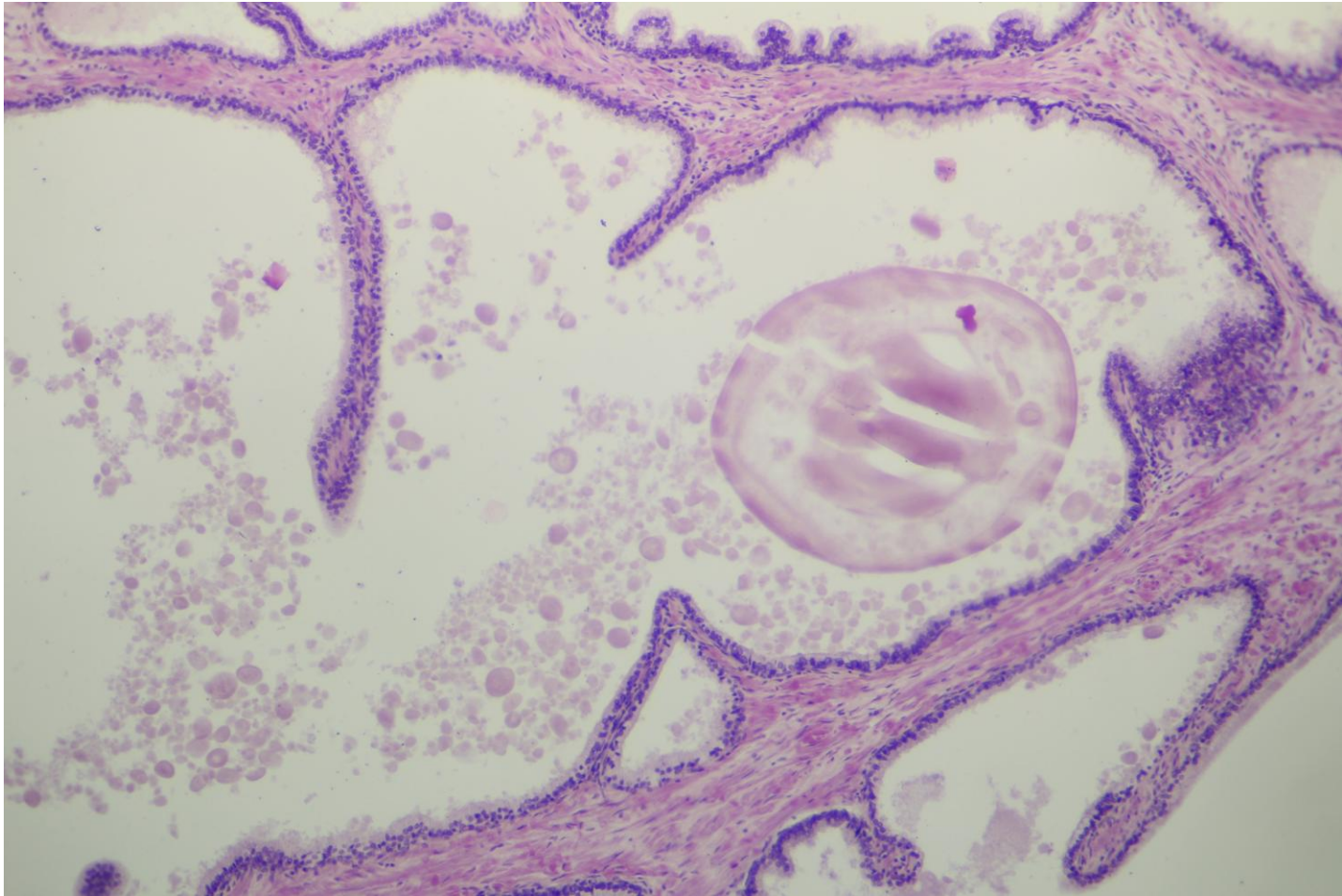

Prostate, fibro-muscular stroma

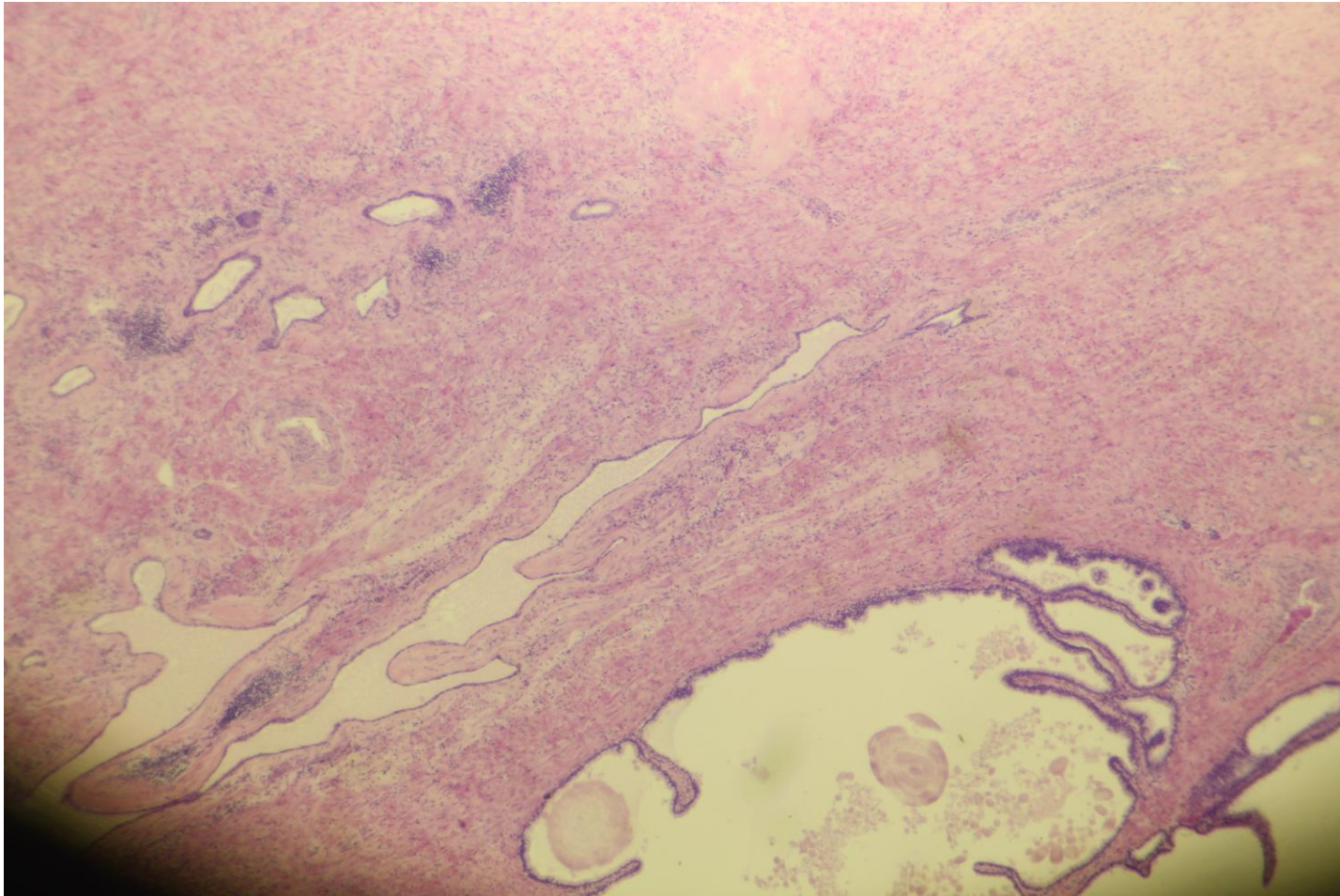

Vas deferens



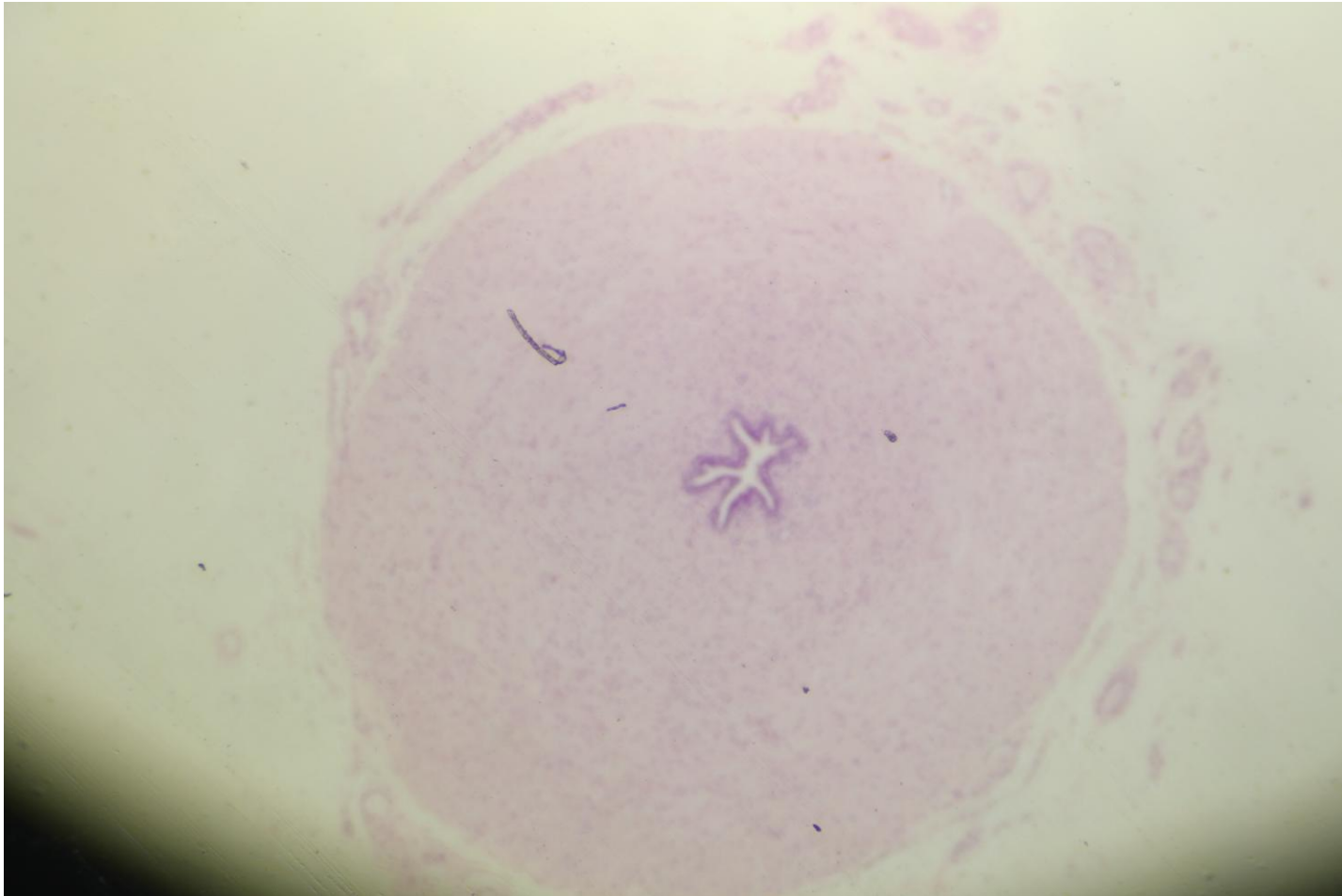

Vas deferens- thick muscular wall







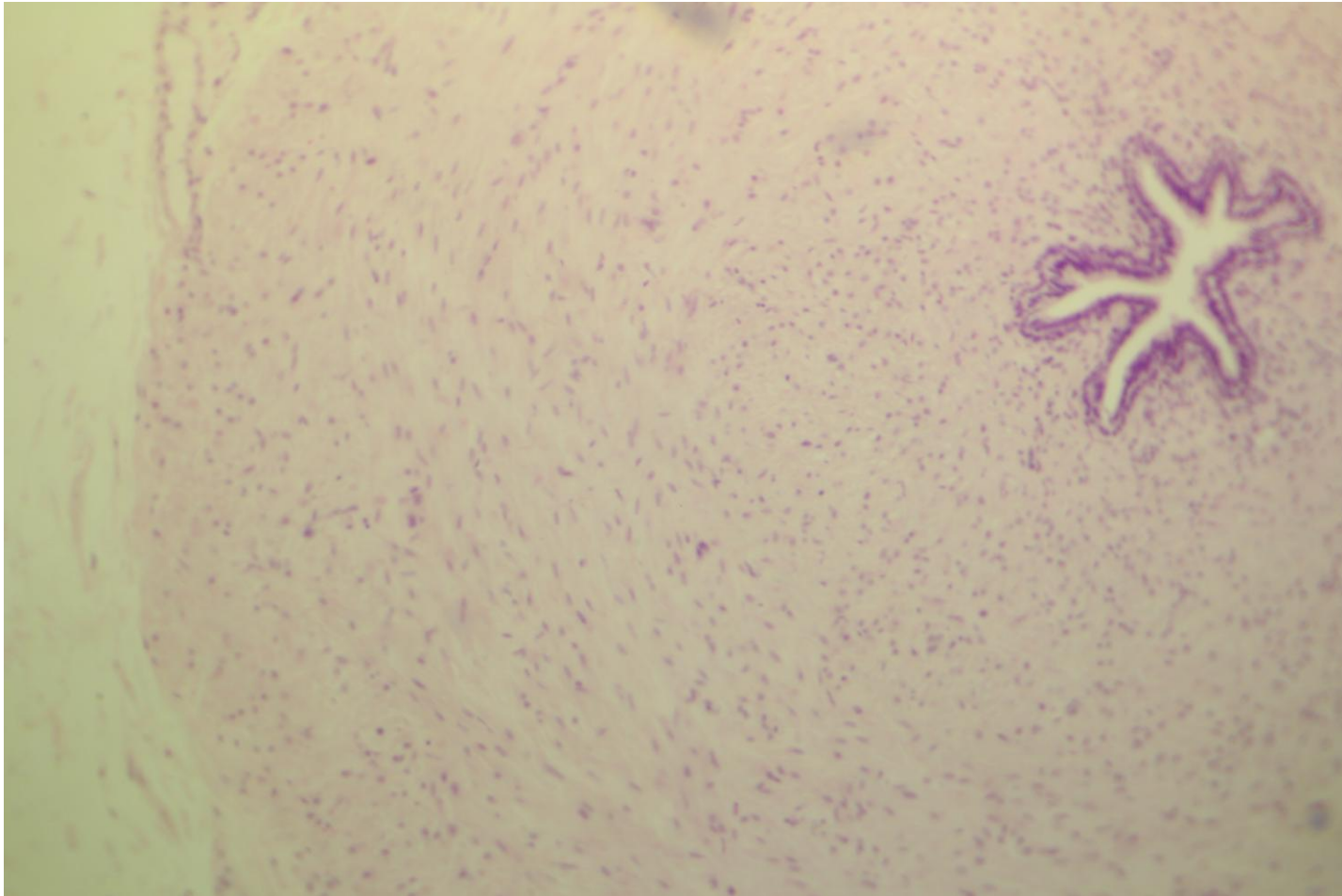

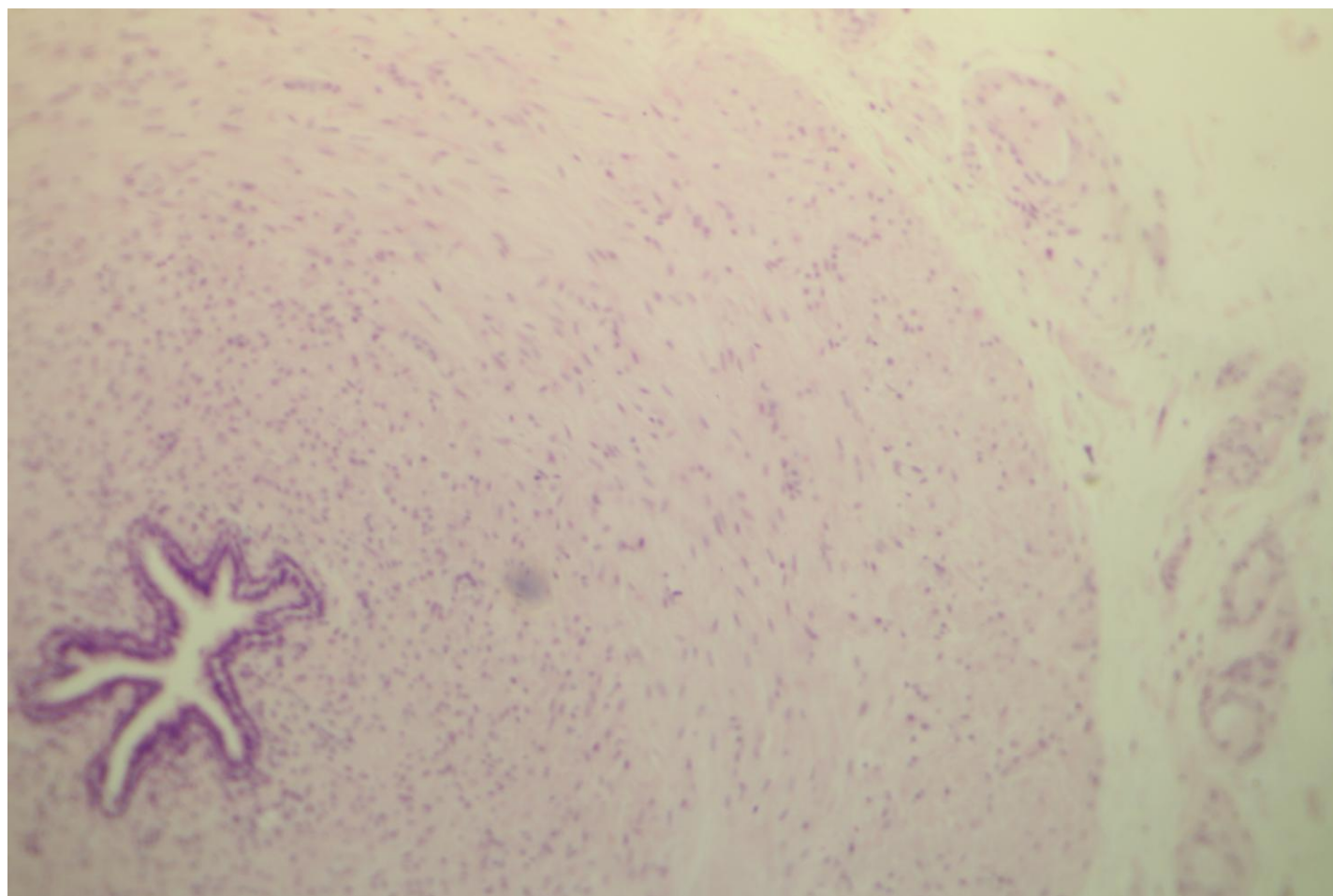

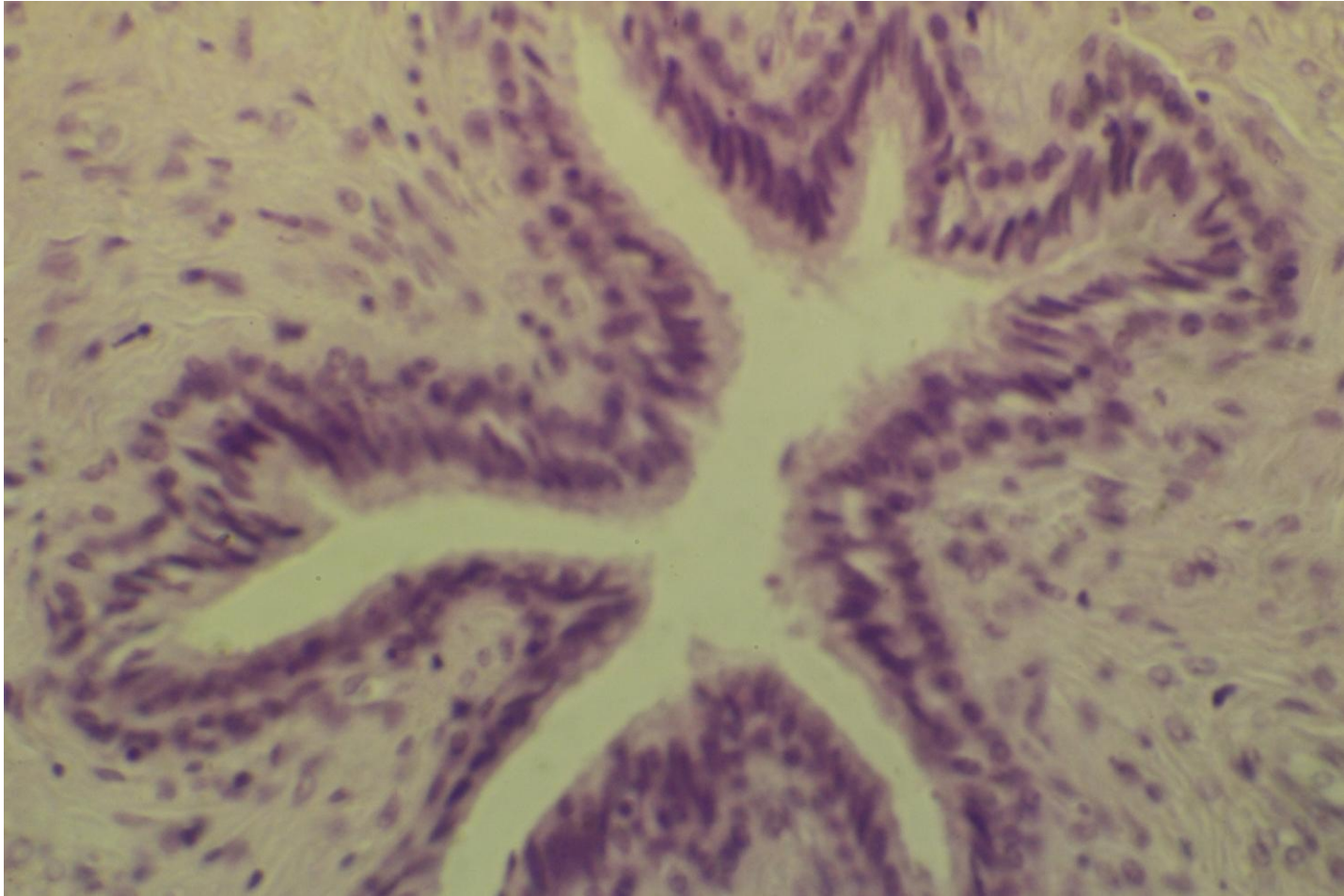

Thank you