Large Intestine



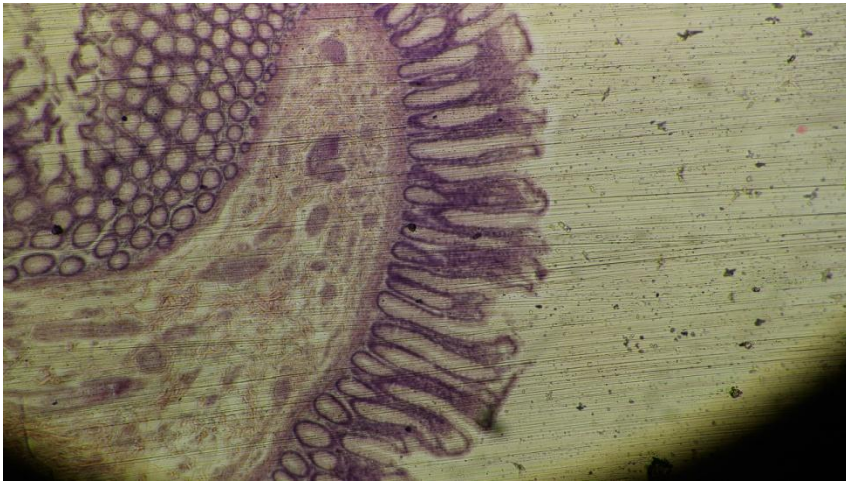

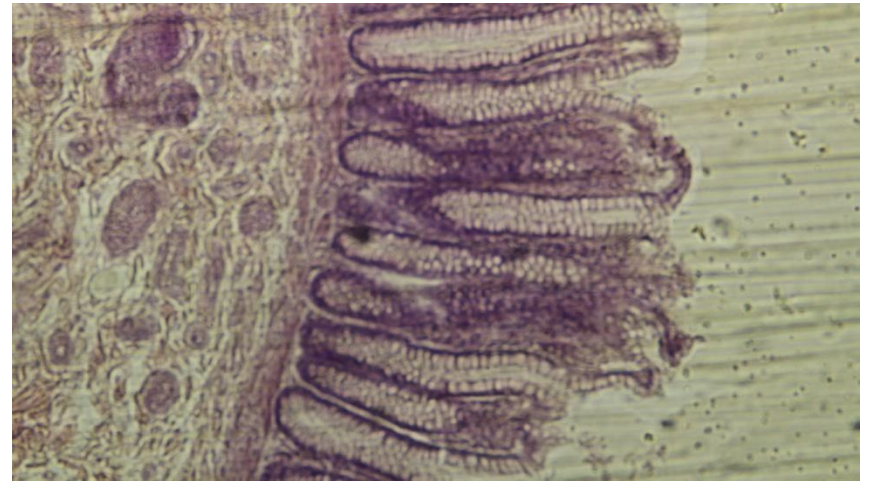

Large intestine with lymphoid follicles



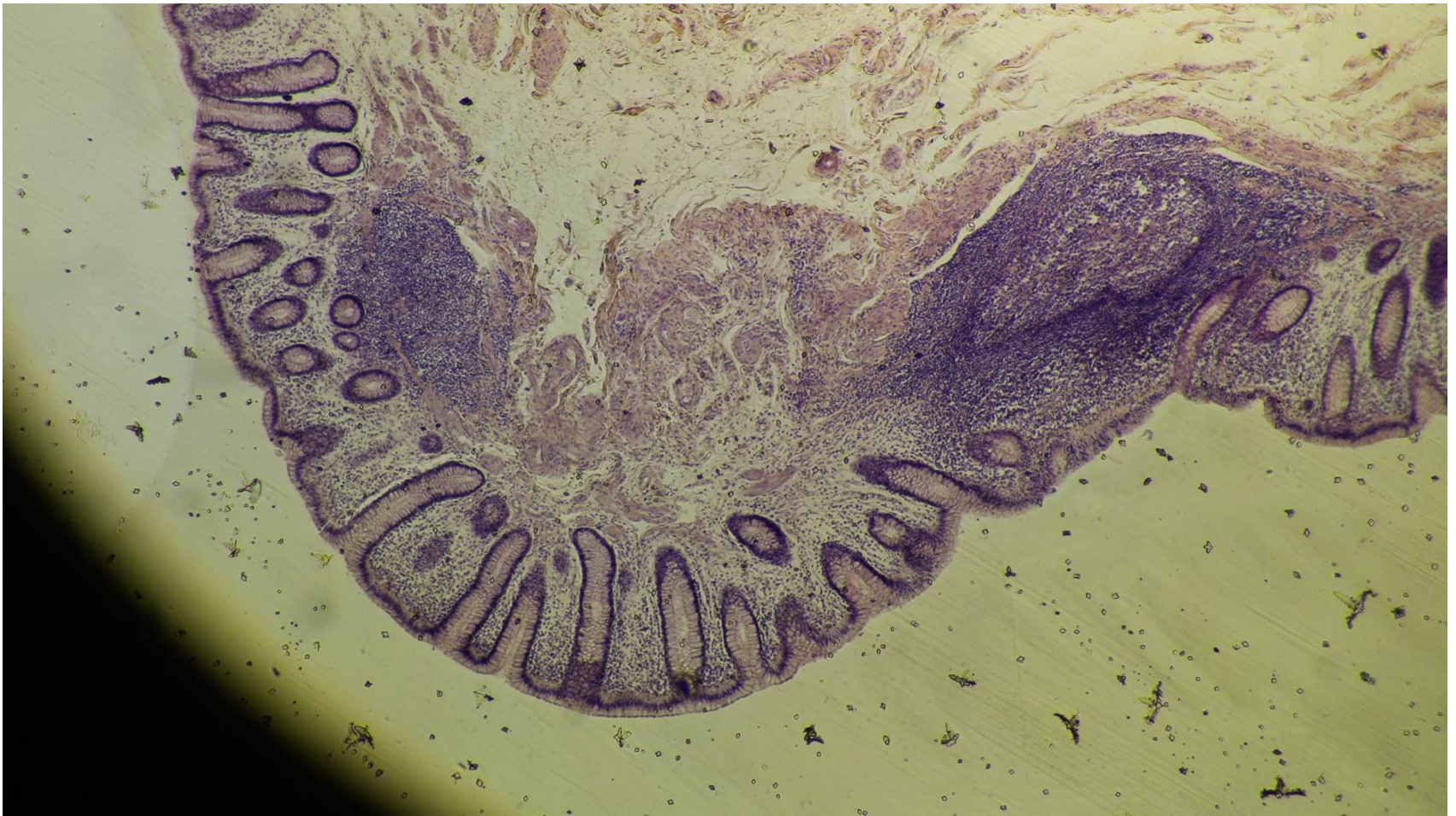

Large Intestine



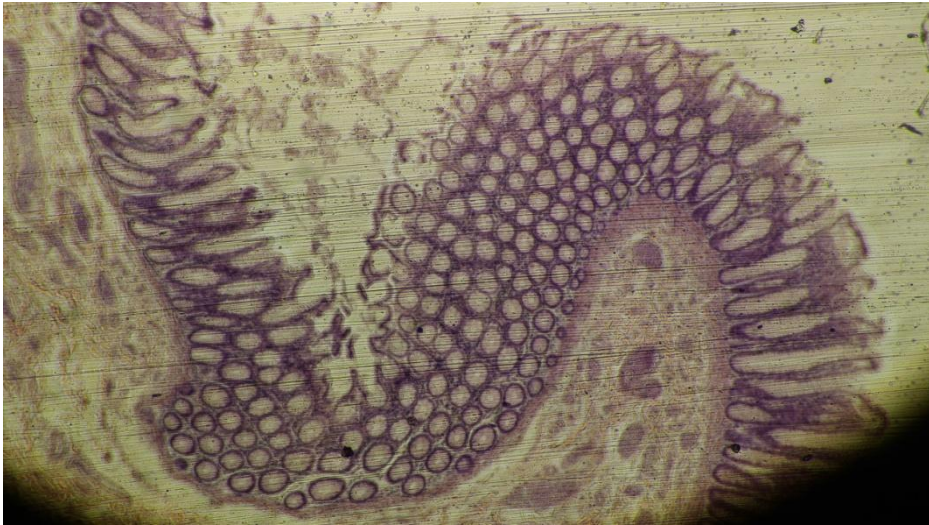

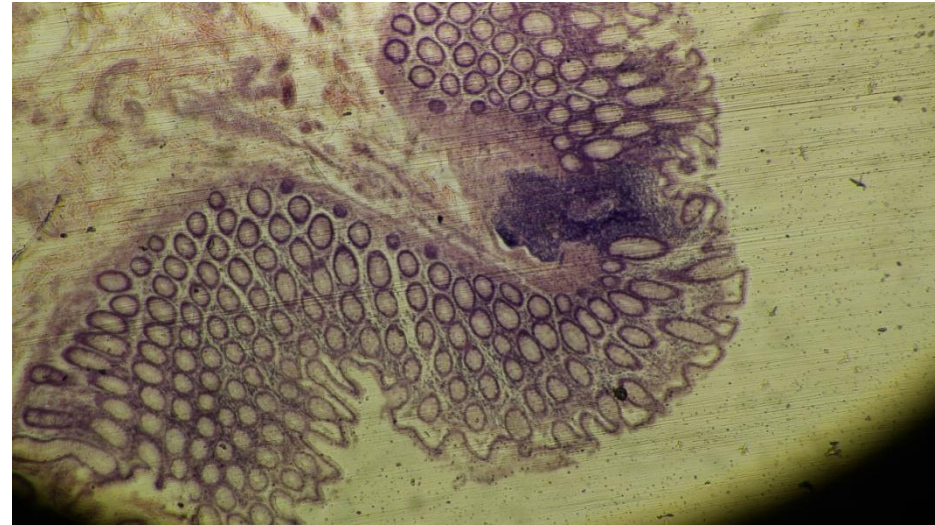

Large I. showing large no. of goblet cells
and lymphoid follicle



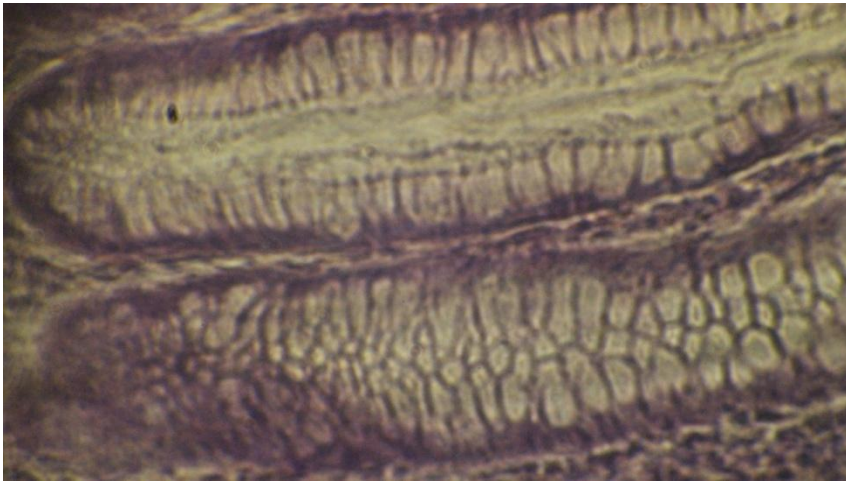

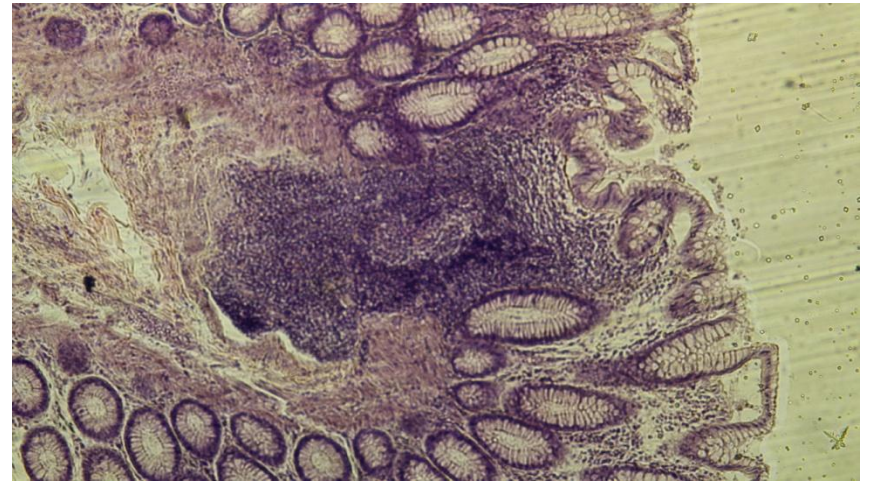

Large I., muscularis layer



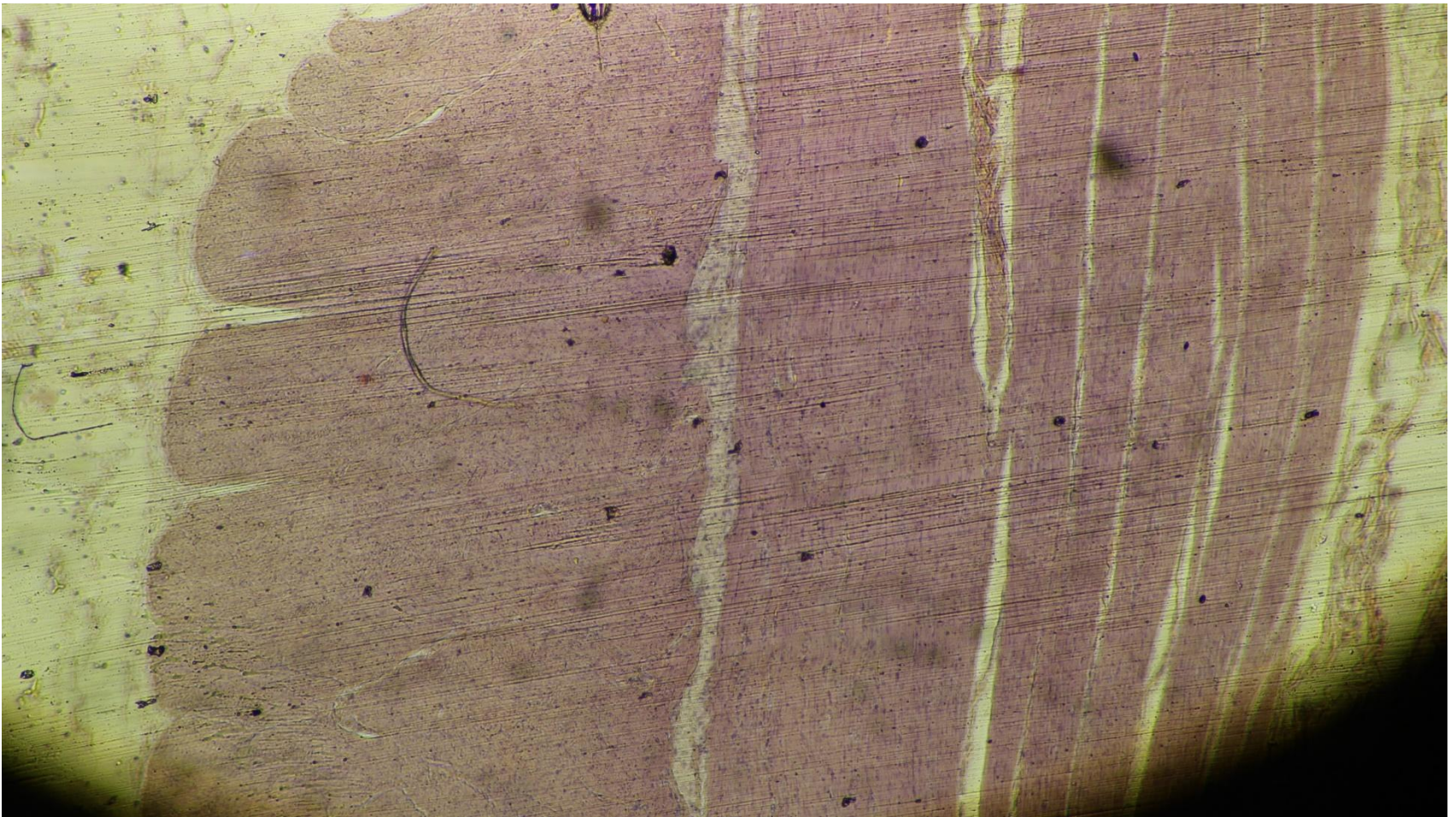

Large Intestine, auerbach plexus



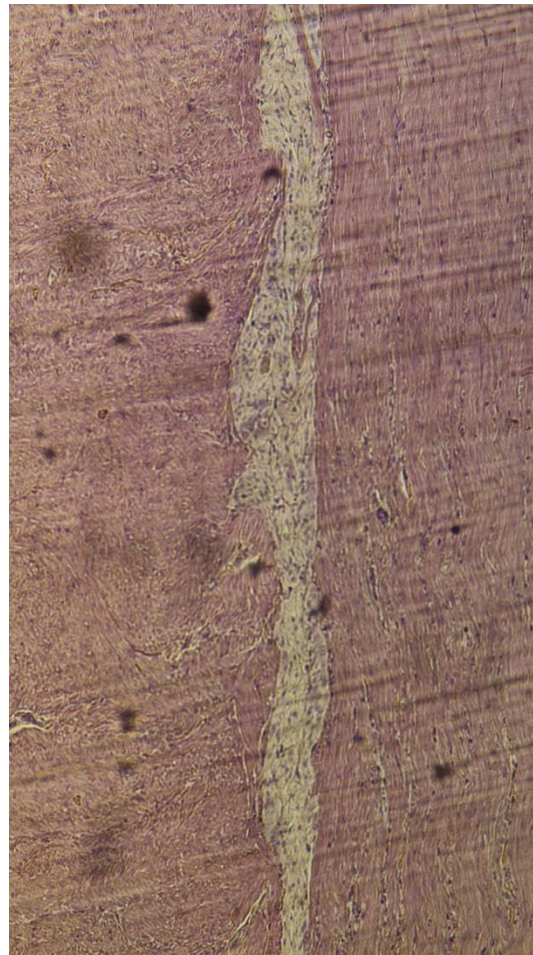

Ano-rectal junction



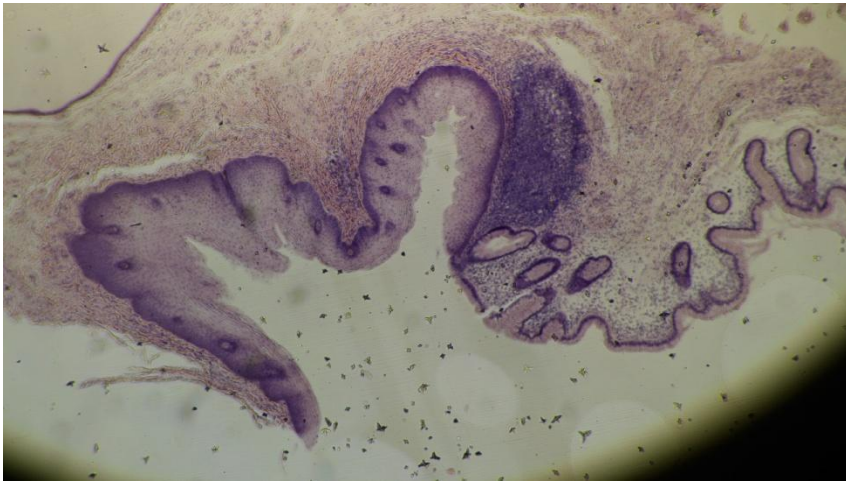

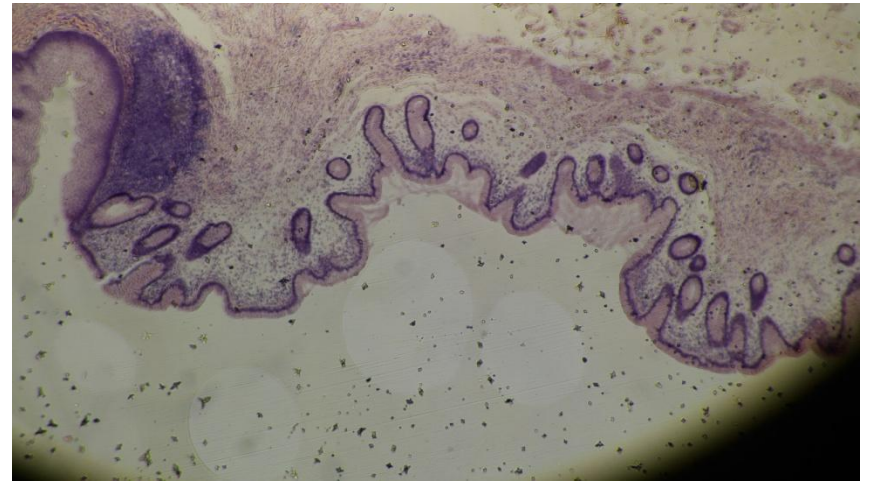

Anal canal, haemorrhoidal venous plexus



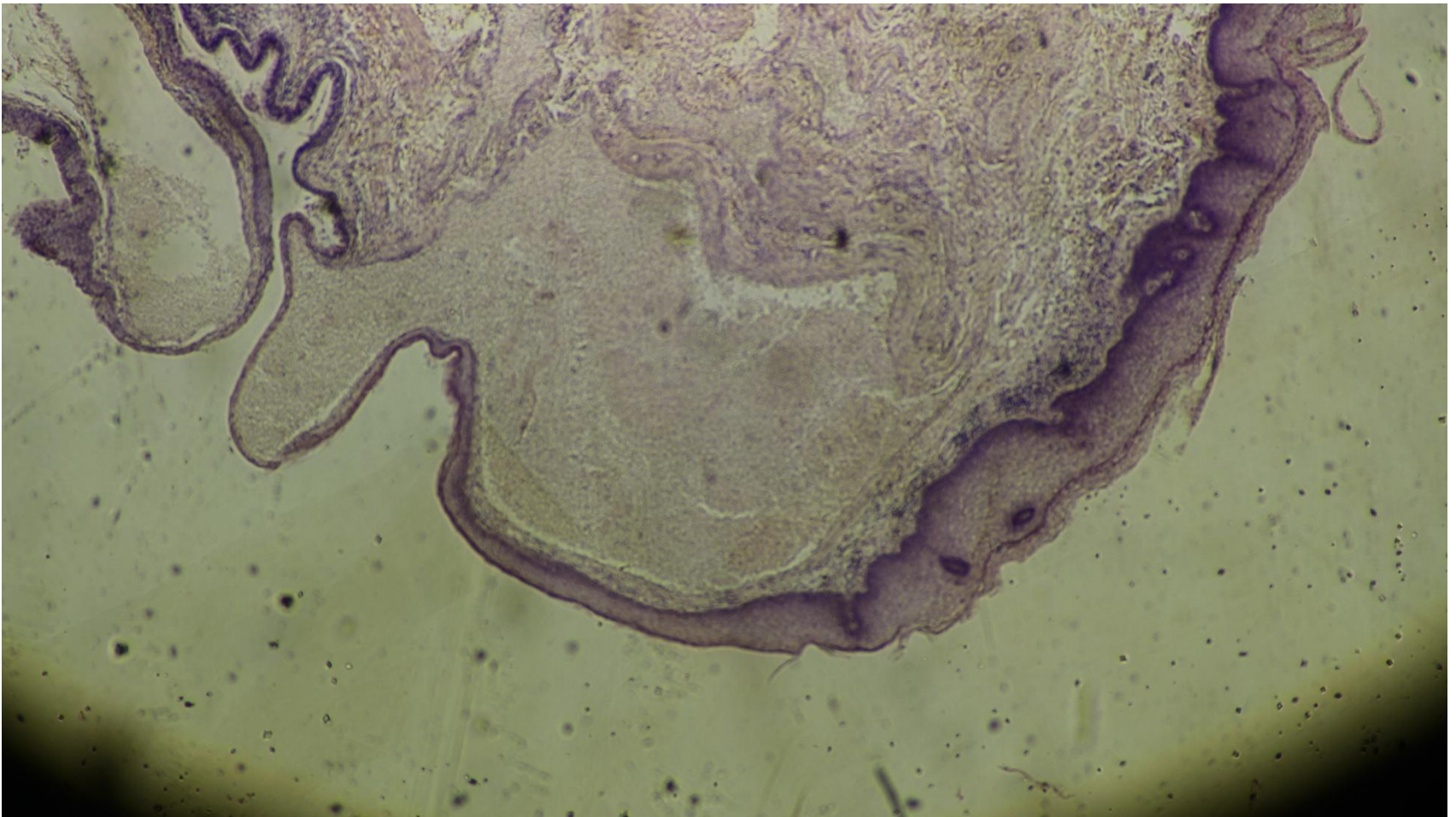

Anal canal, haemorrhoidal venous plexus



Anal canal, haemorrhoidal venous plexus



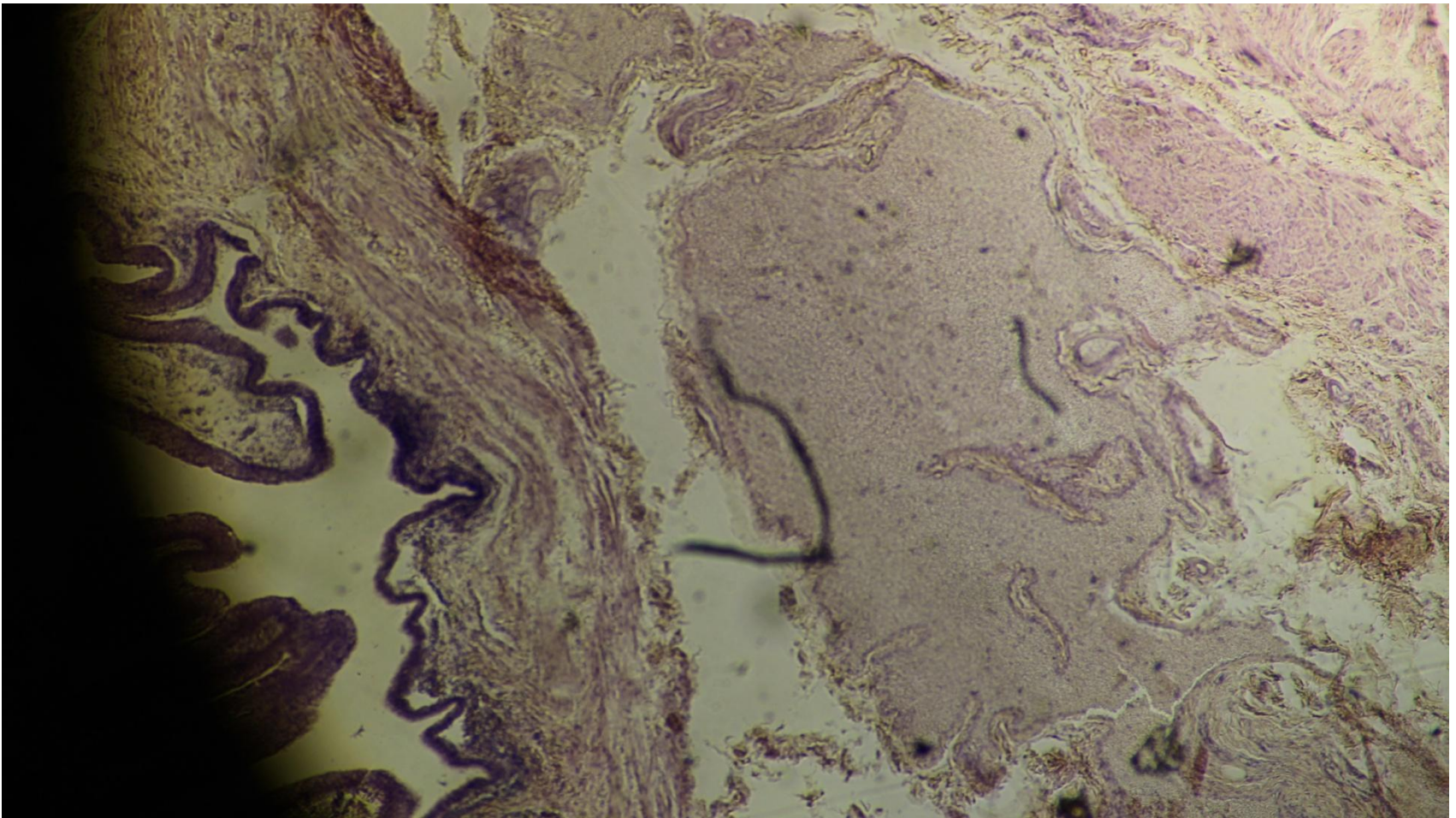

Anal canal, lower part



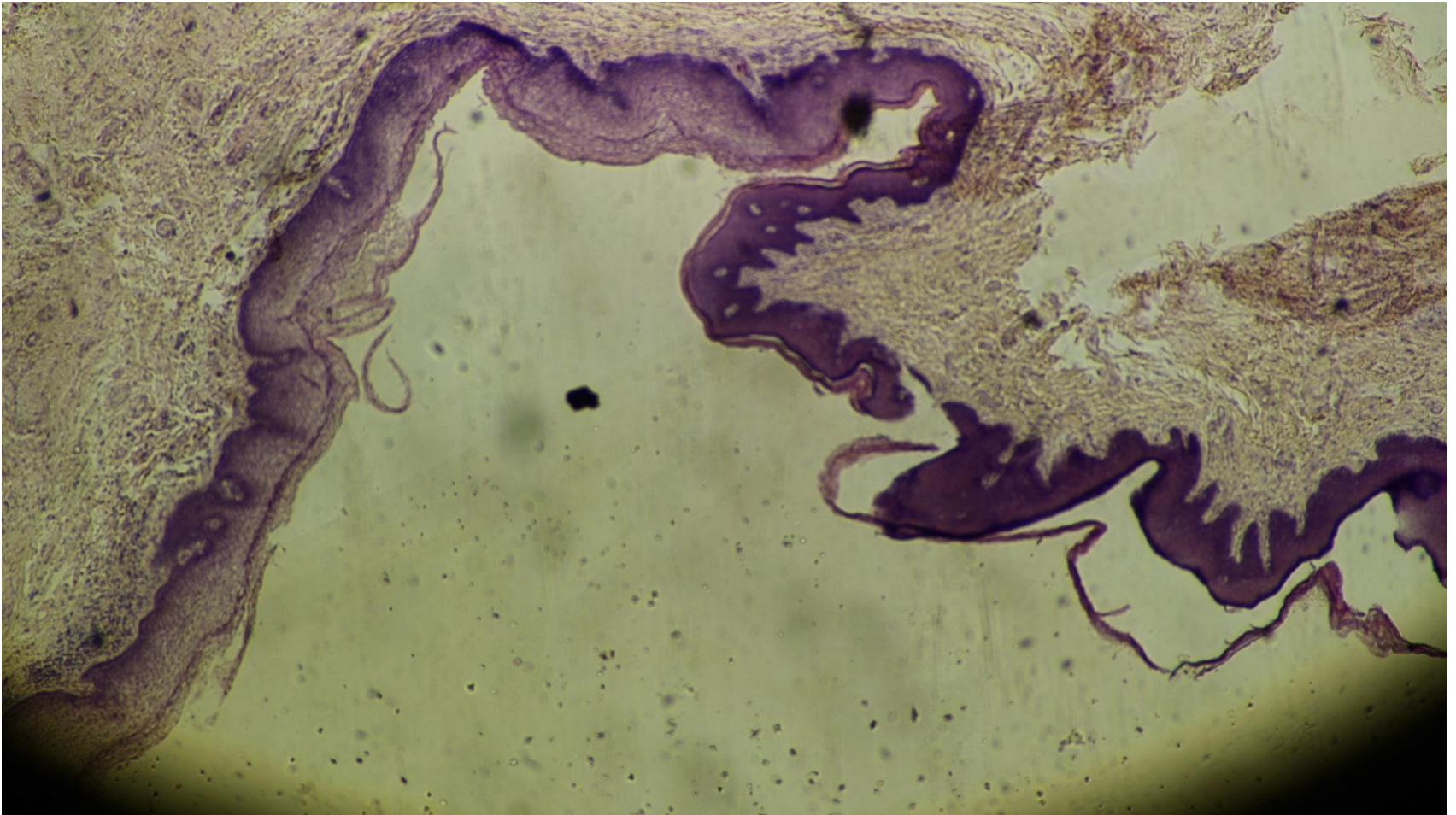

Appendix



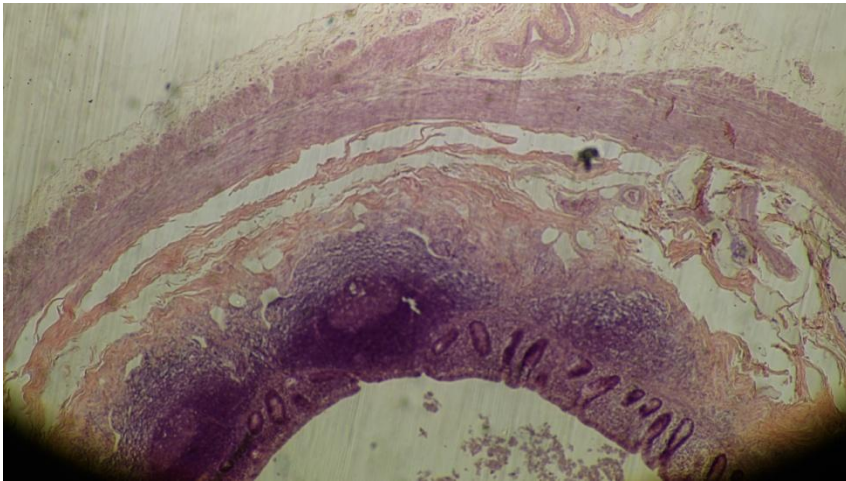

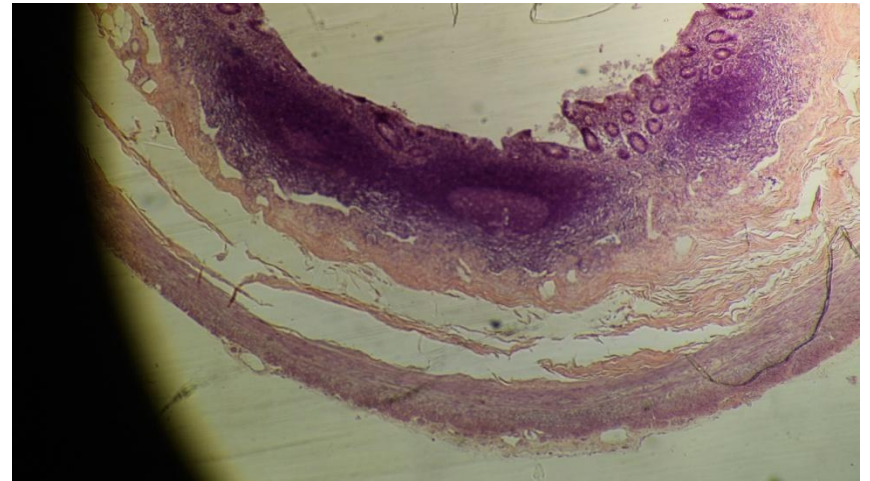

Appendix

