Digestive system lab

Lip

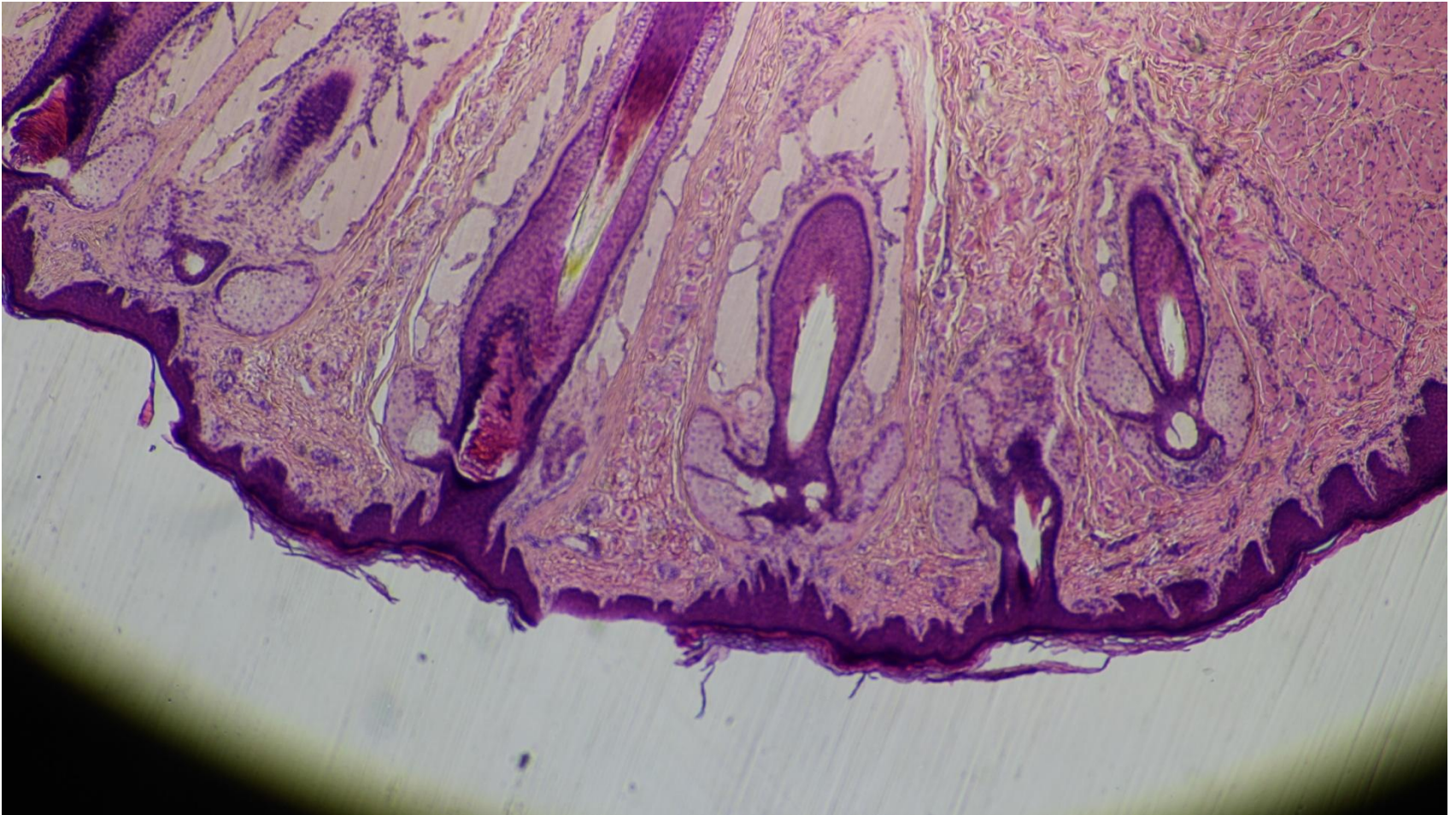

Hair follicle and sebaceous gland

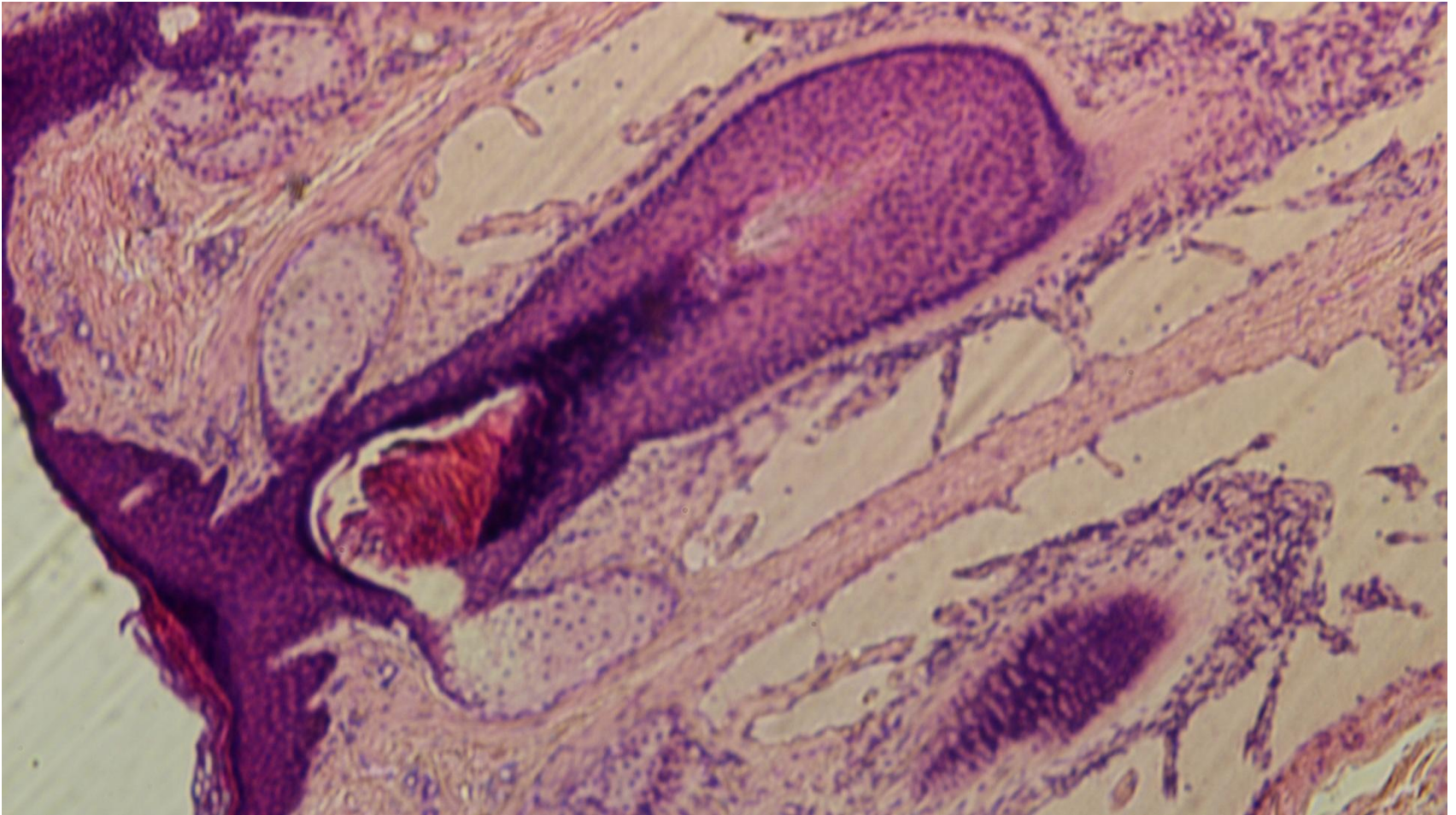

Labial glands (salivary glands)

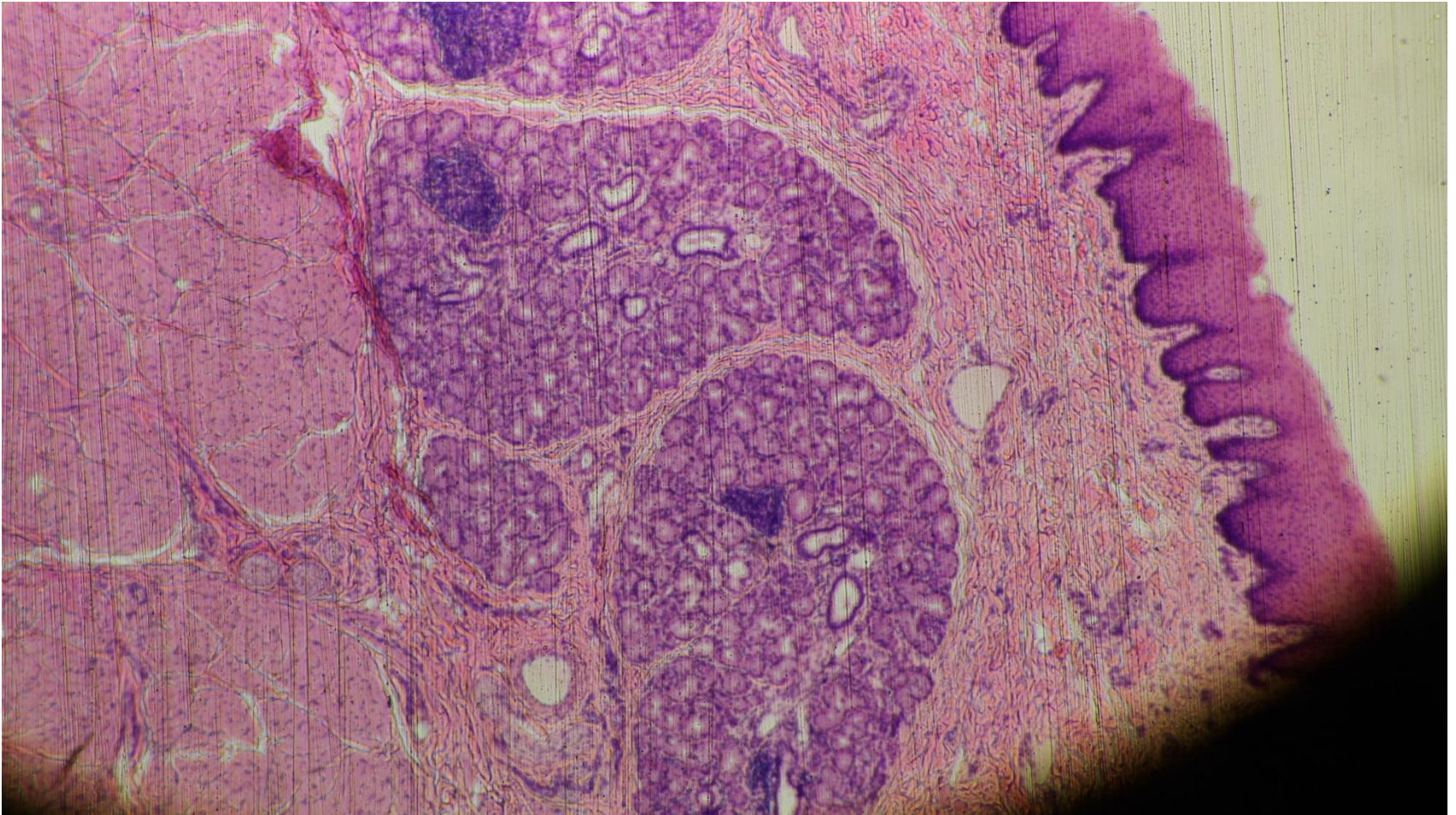

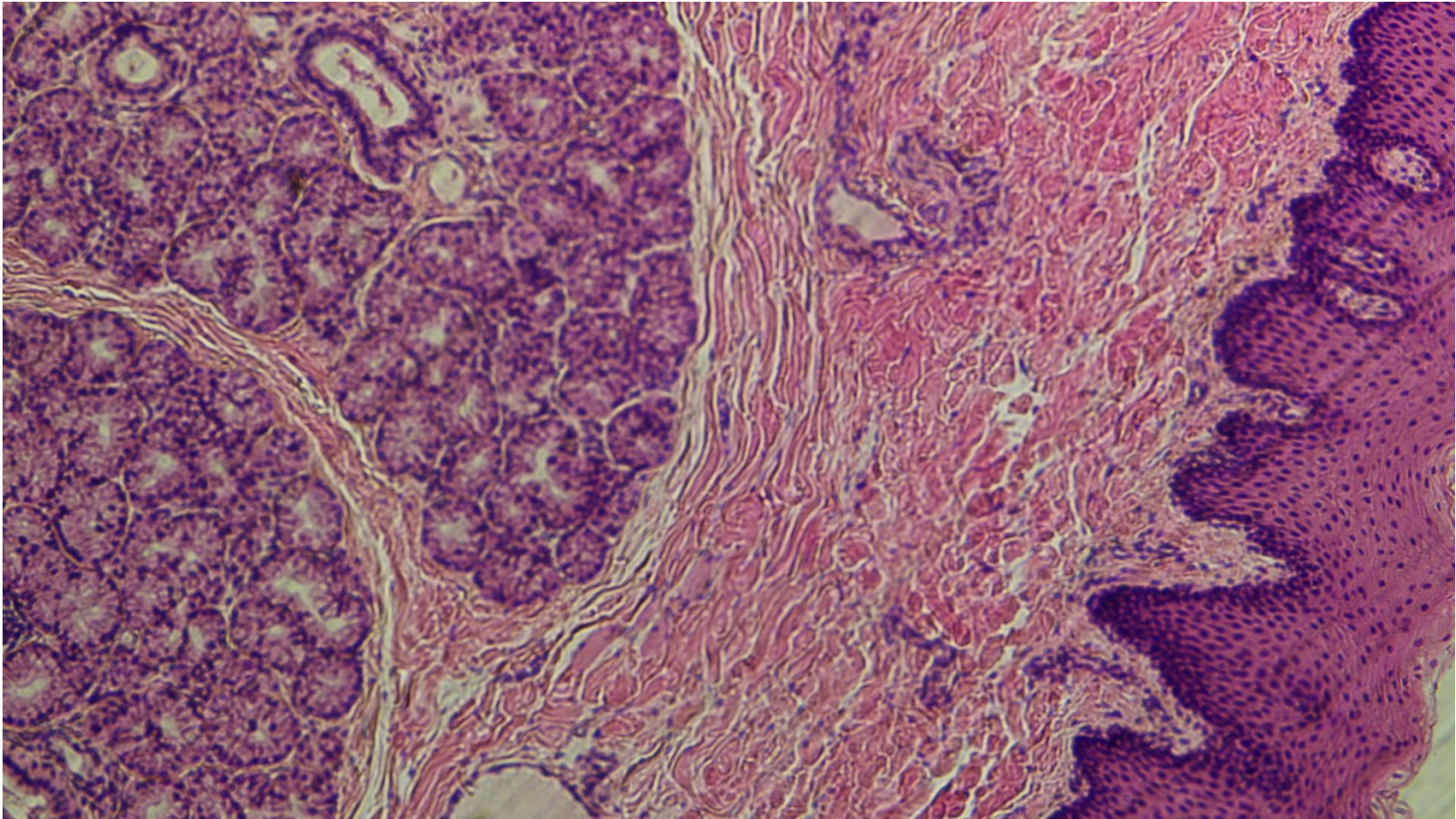

Lip, red line



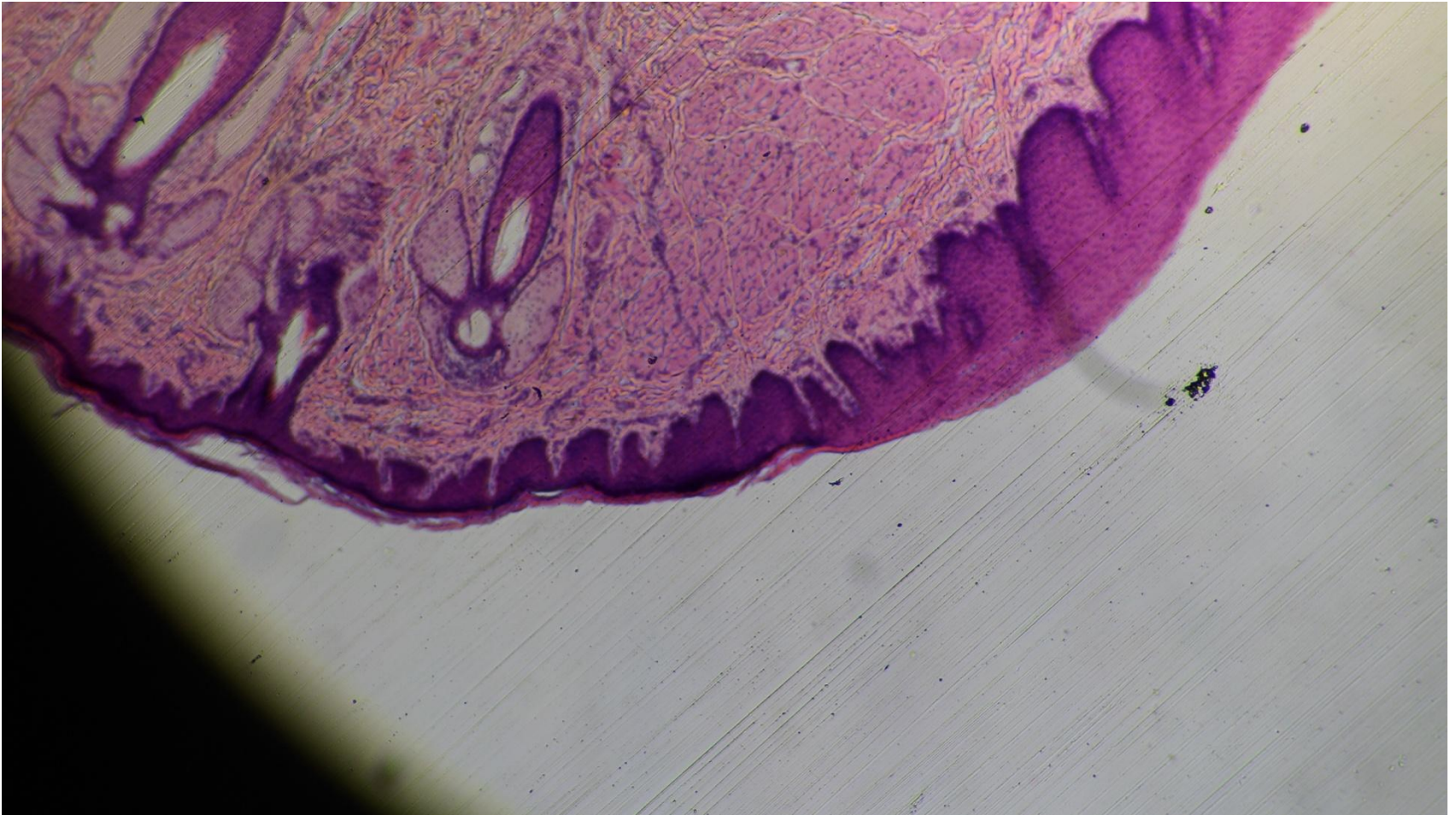

Tongue, smooth surface

Lymphatic nodule (GALT)

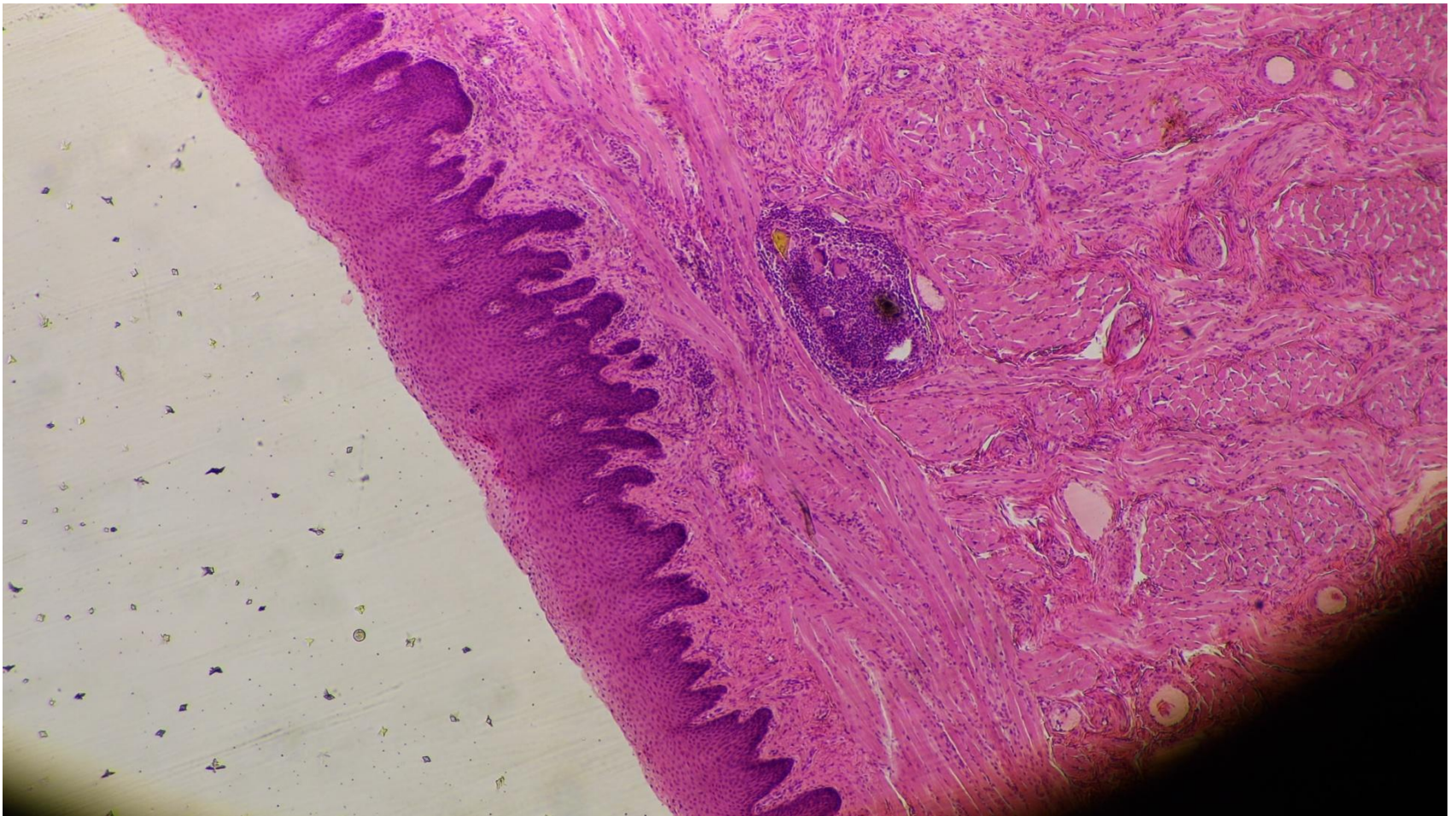

Fungiform papillae



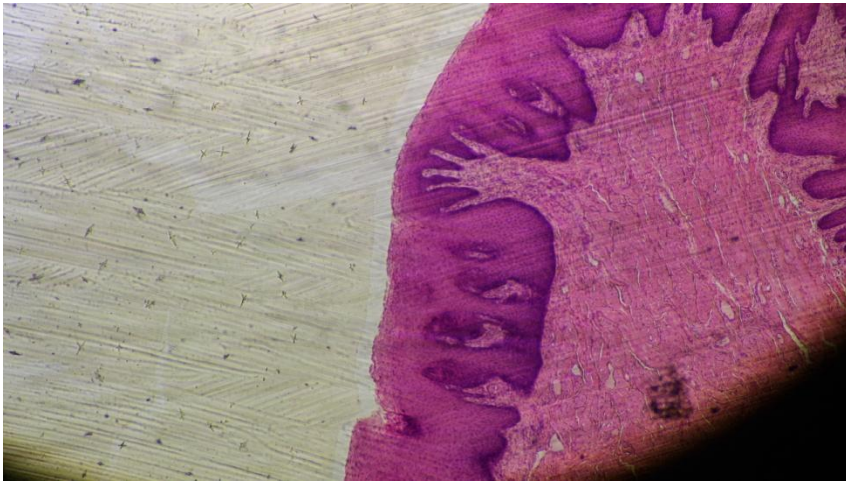

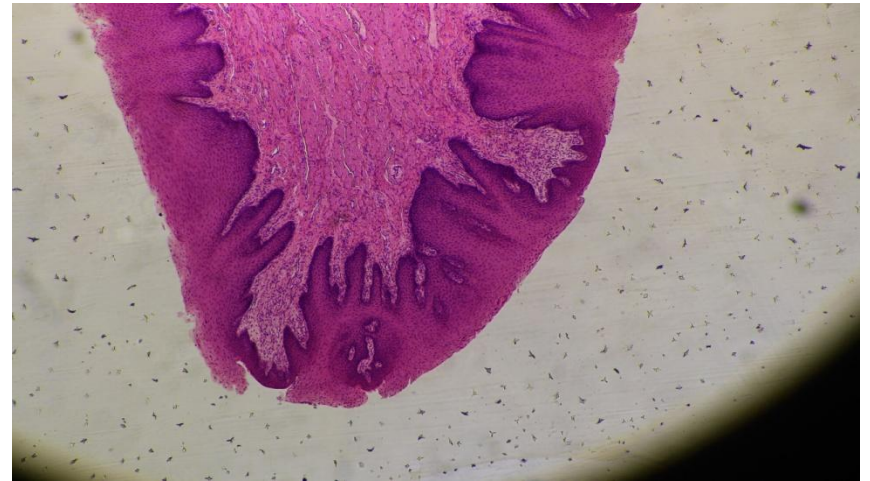

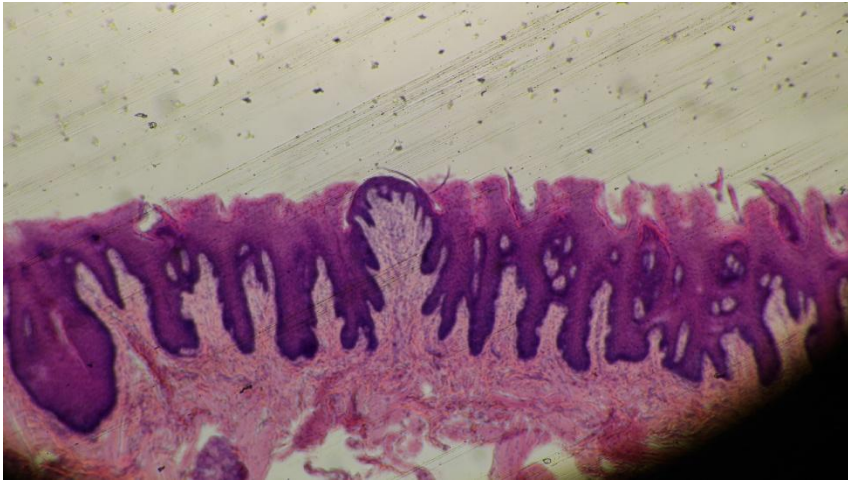

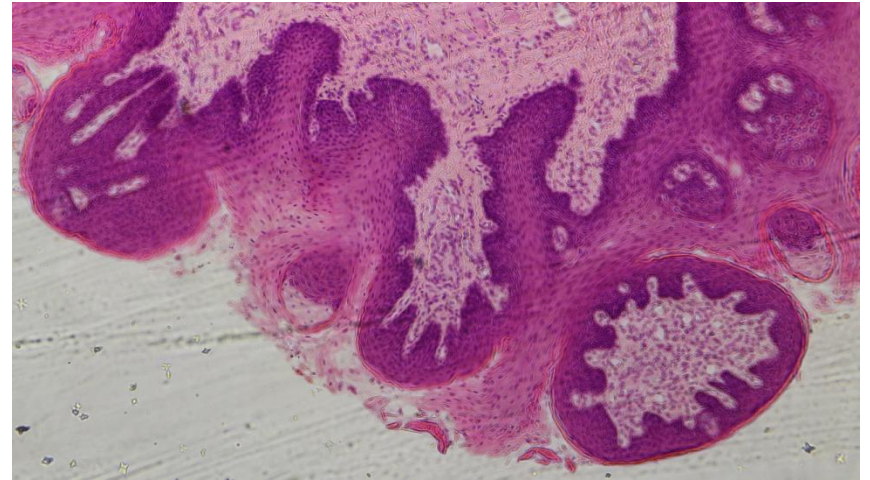

Tongue, dorsal surface, Filiform papillae

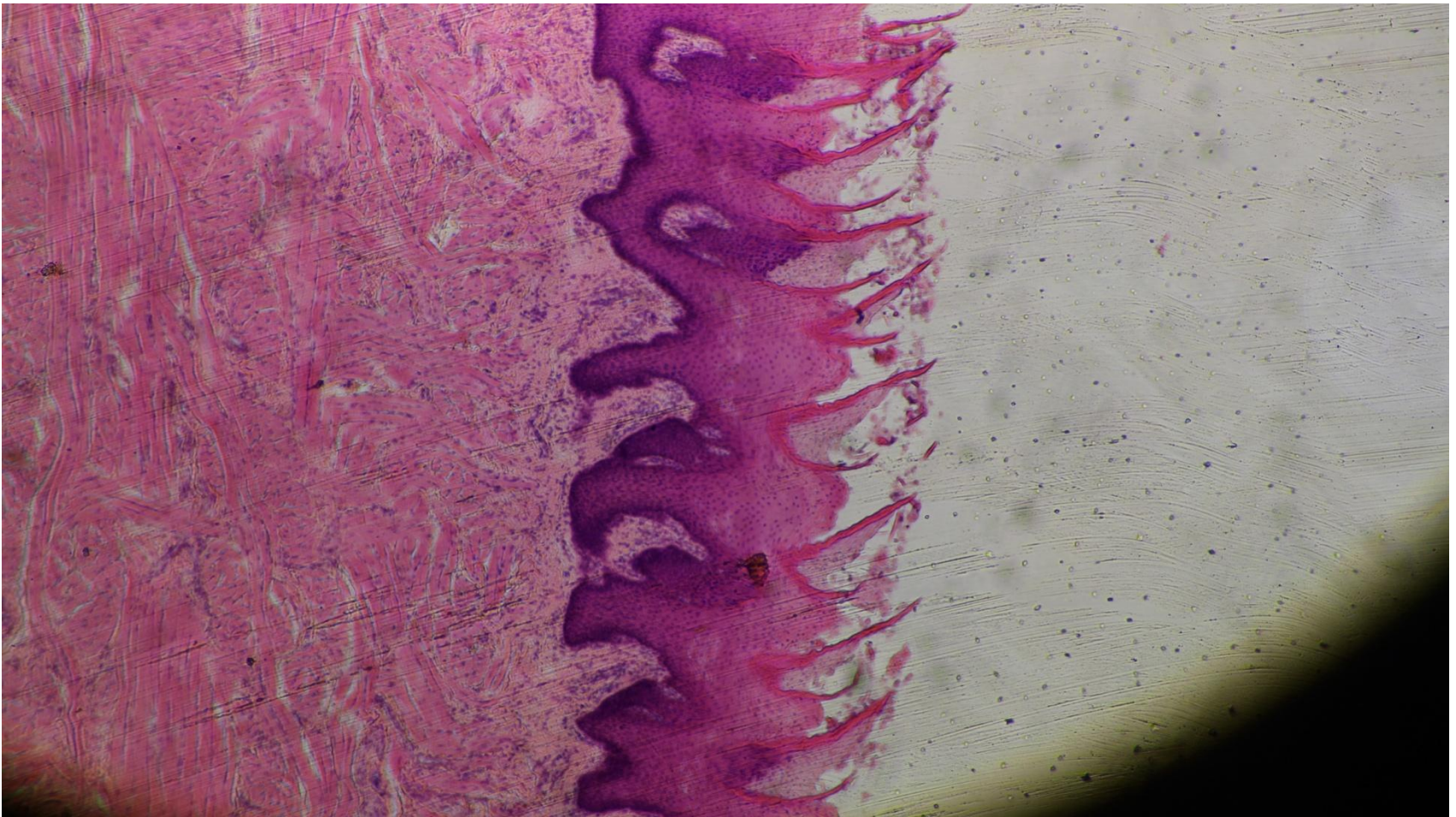

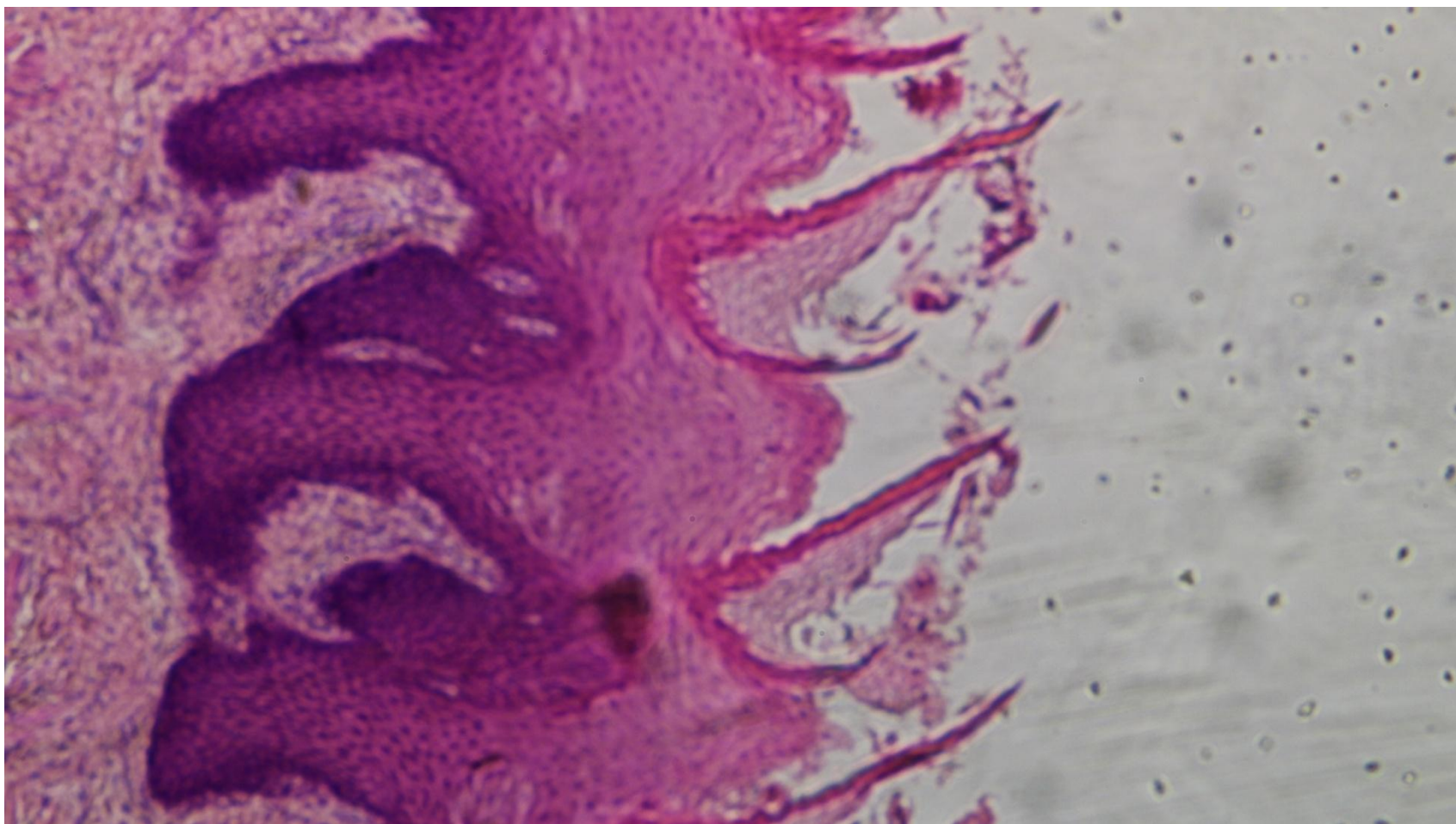

Tongue, skeletal muscles

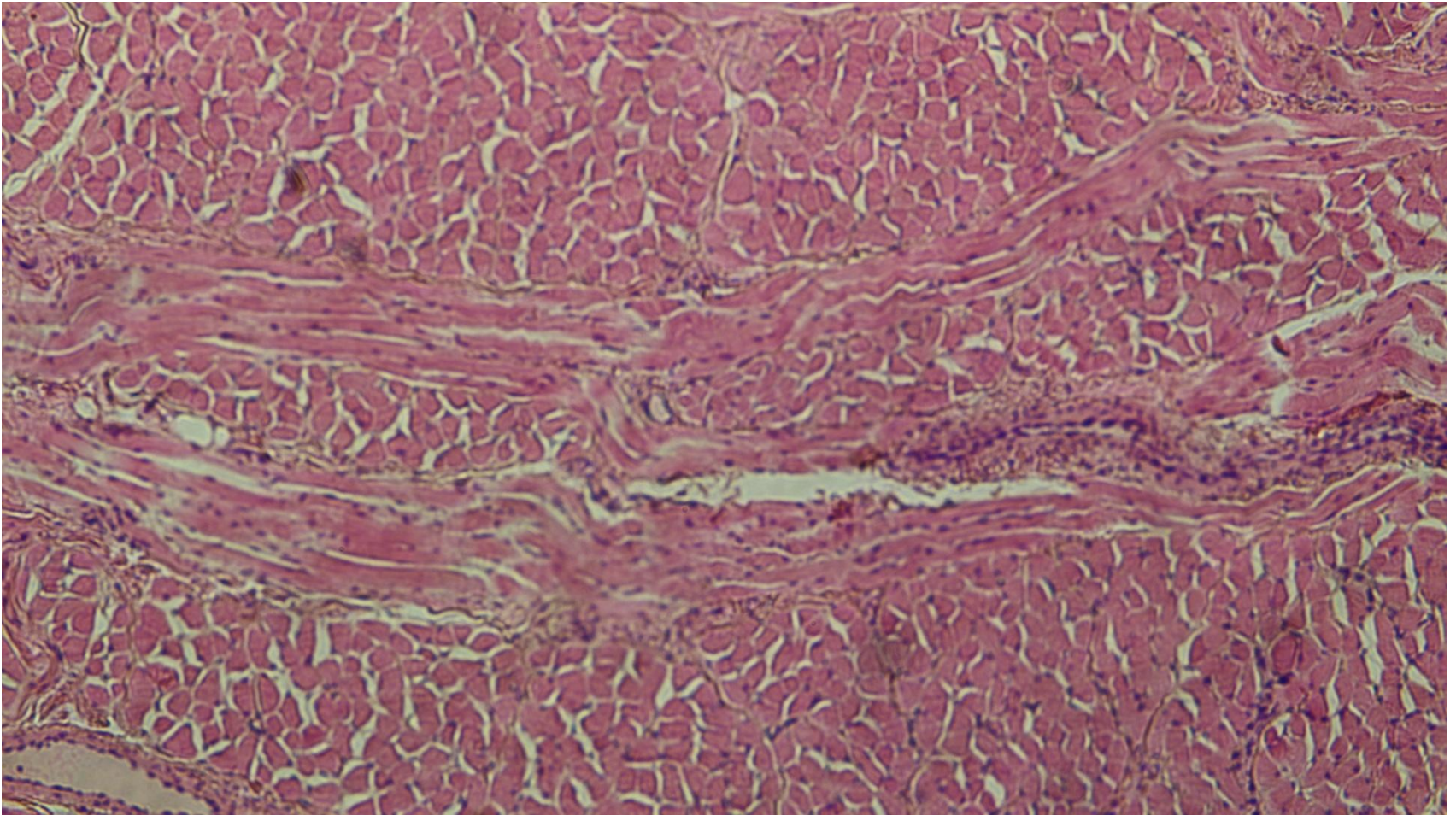

Circumvalate papillae

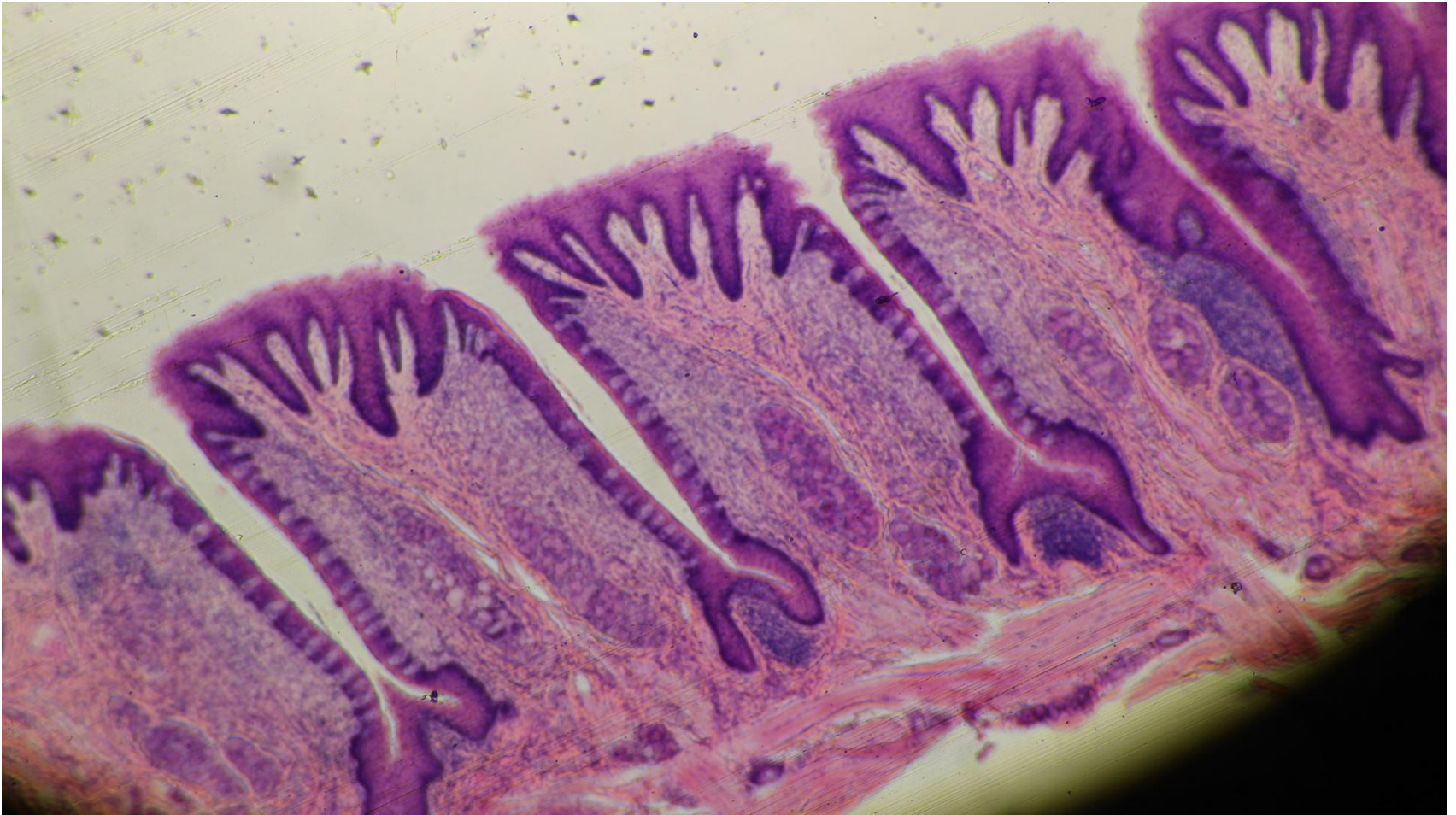

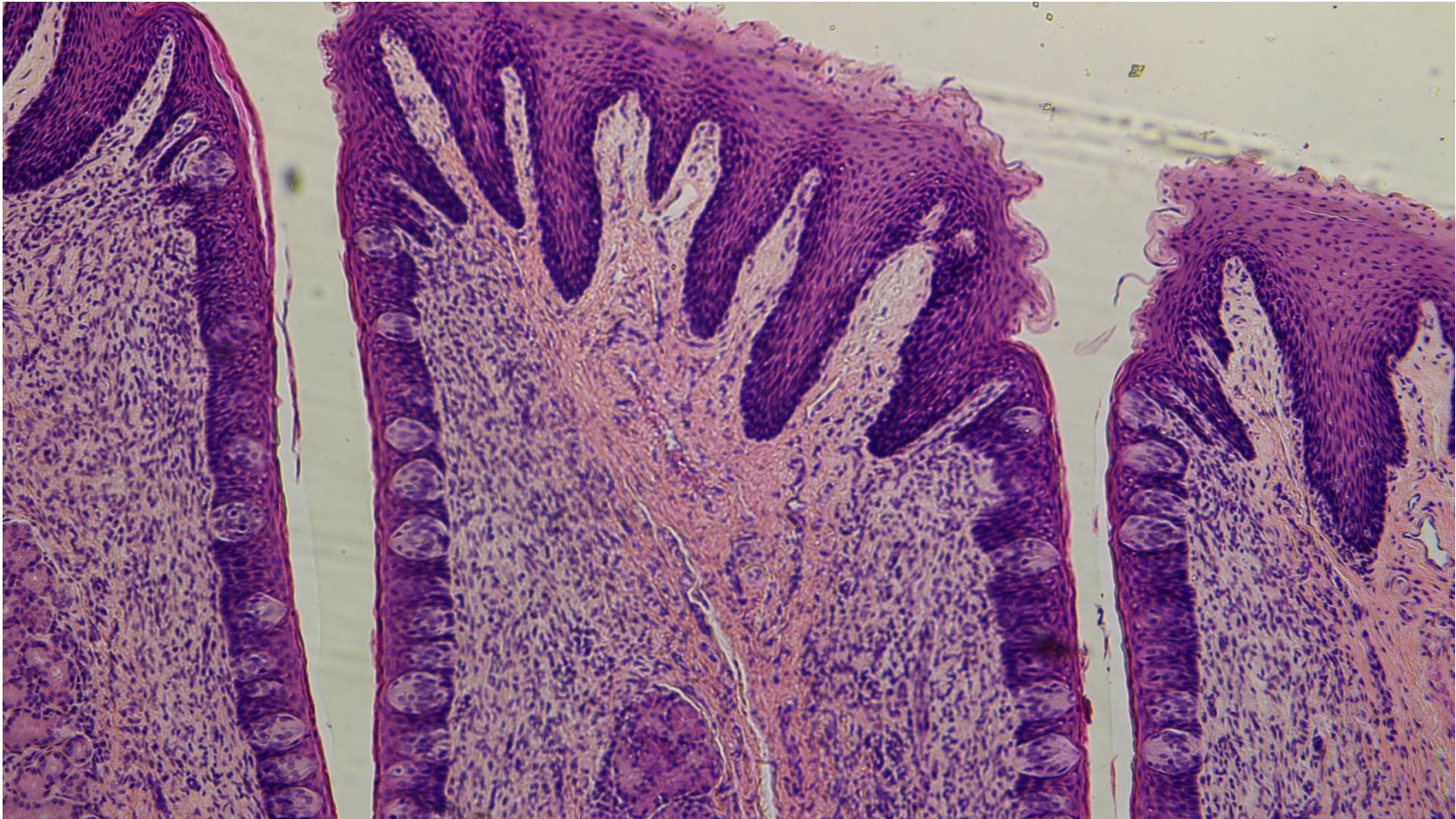

Von Ebner's glands, lymphatic nodules



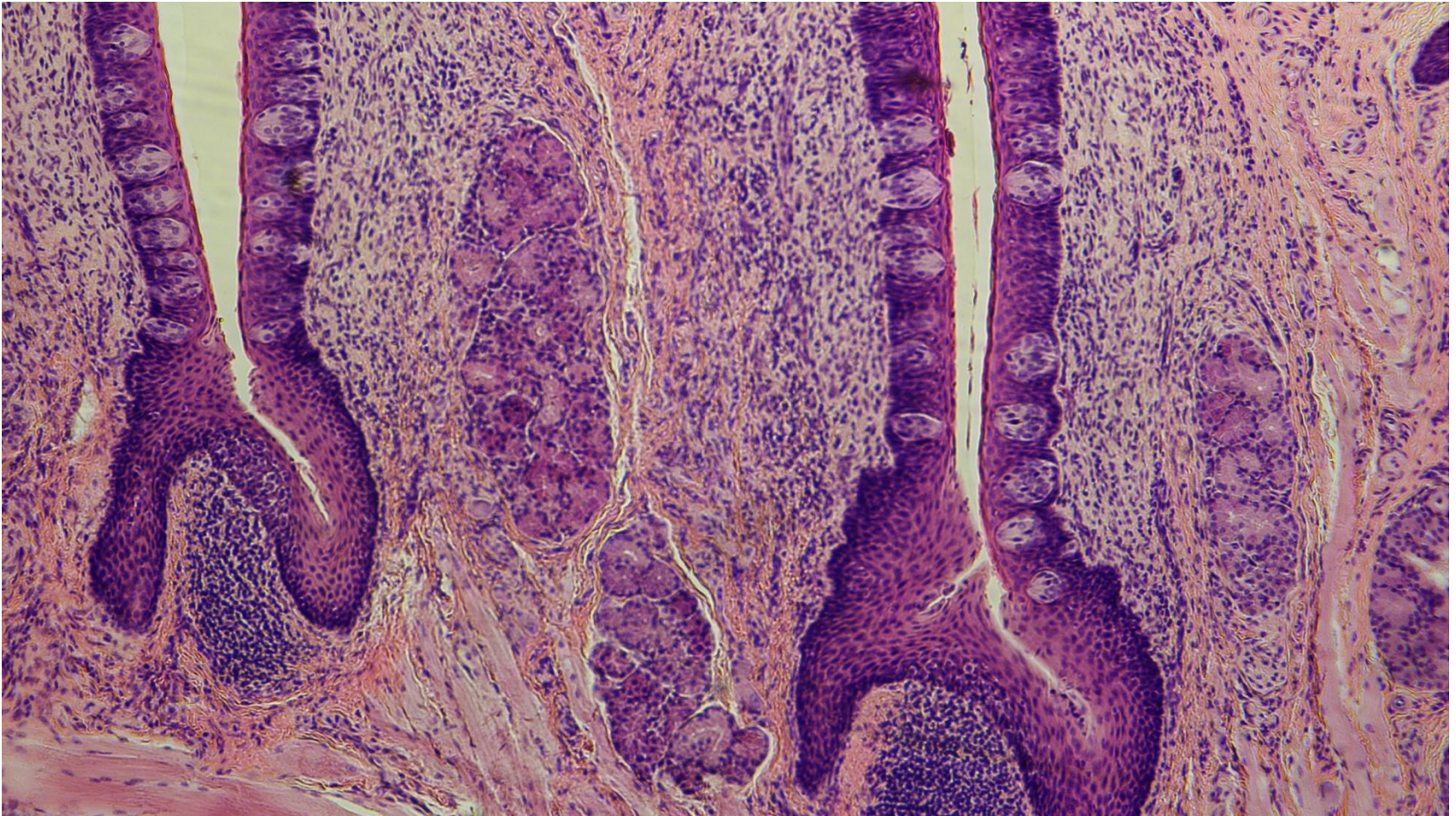

Taste buds

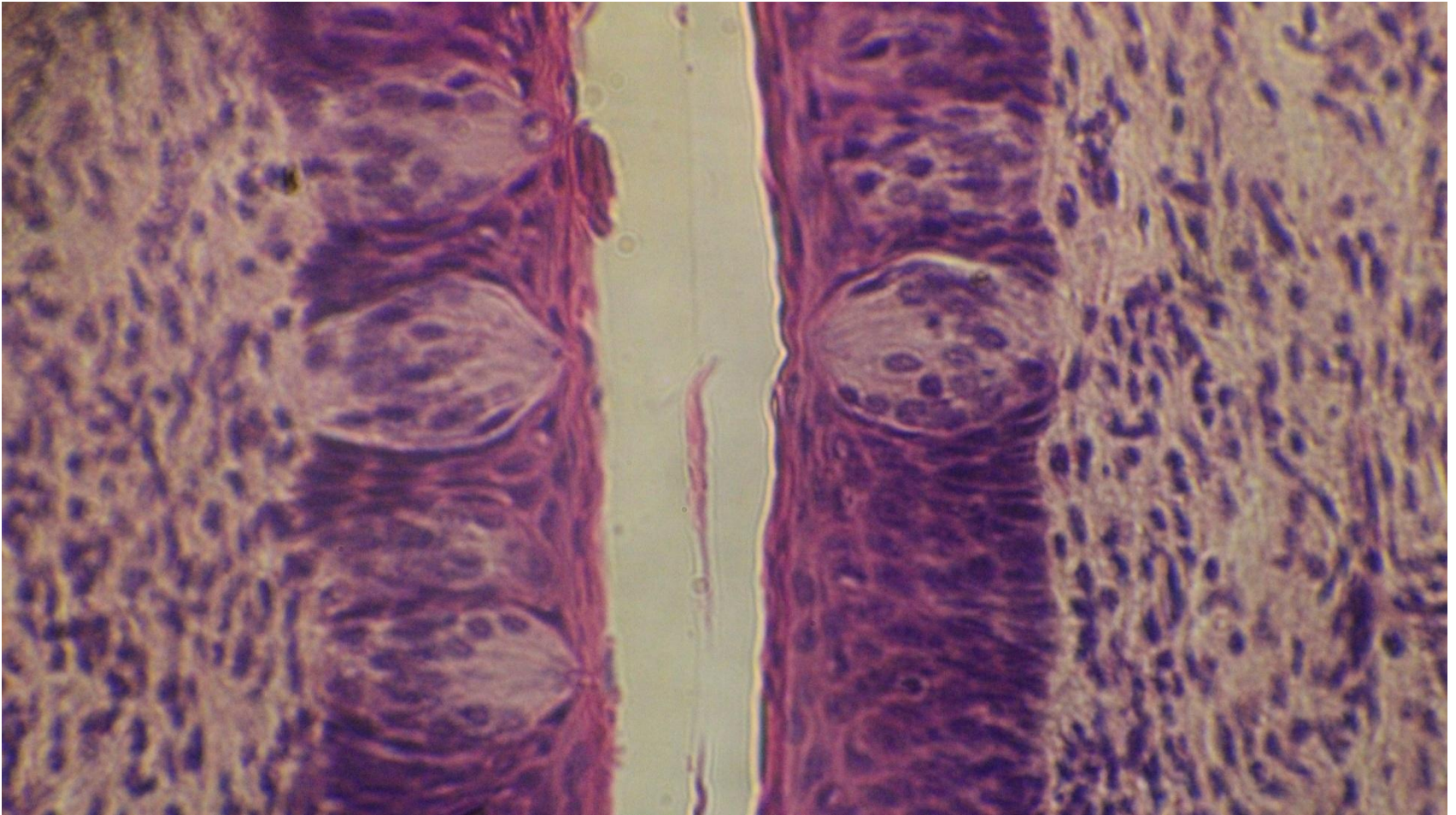

VonEbnor's glands-Serous glands



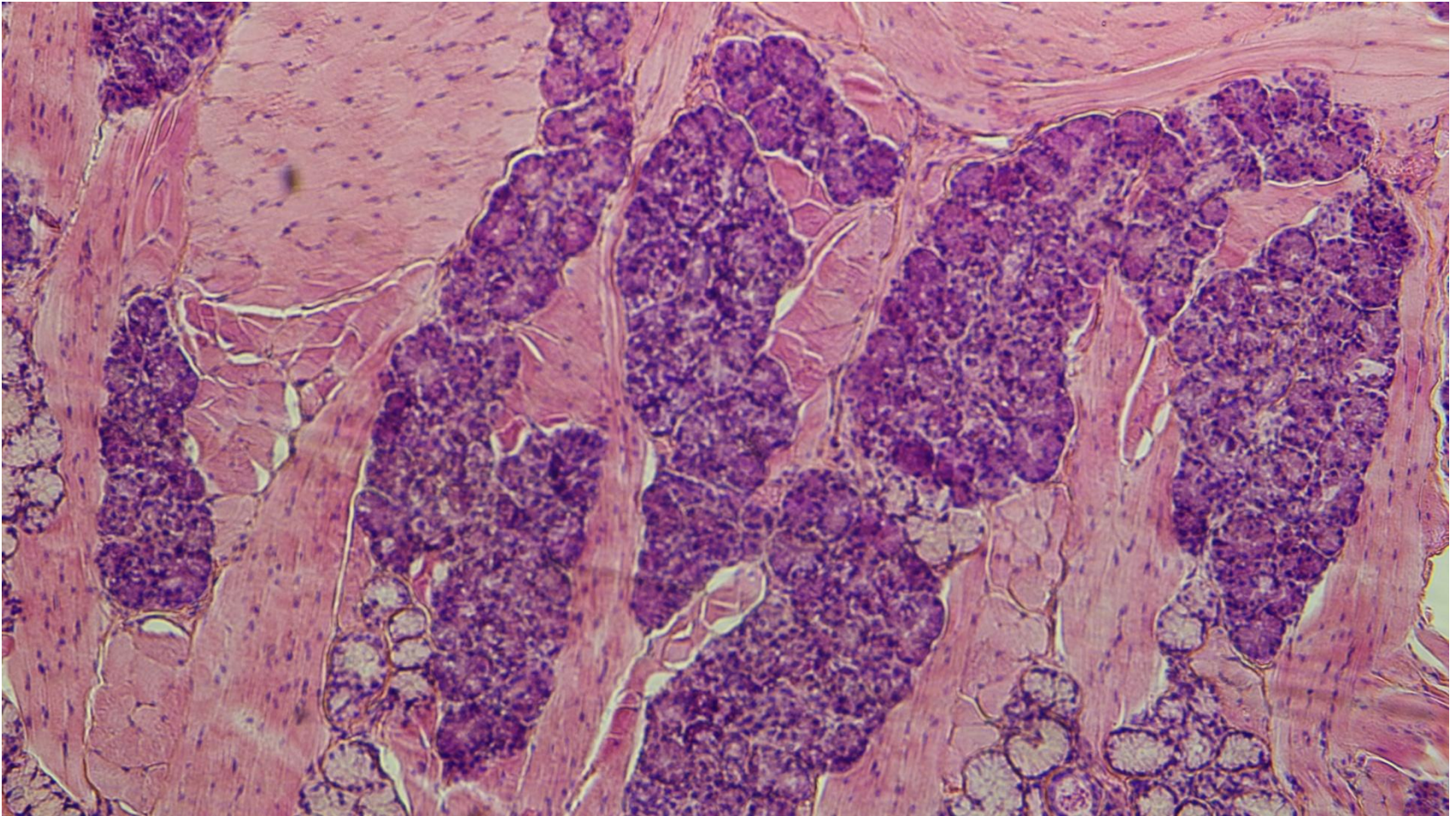

Mucous glands





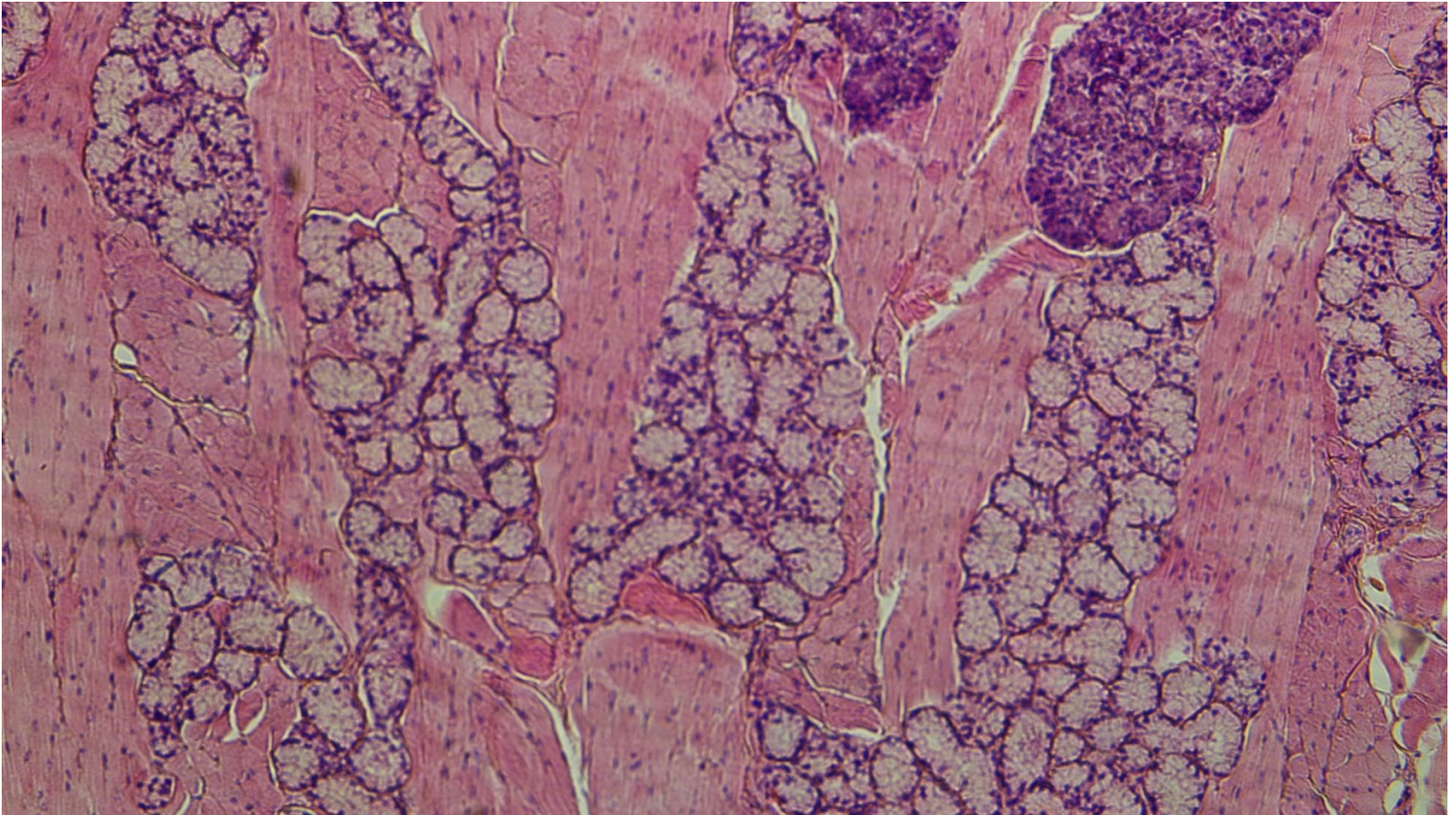

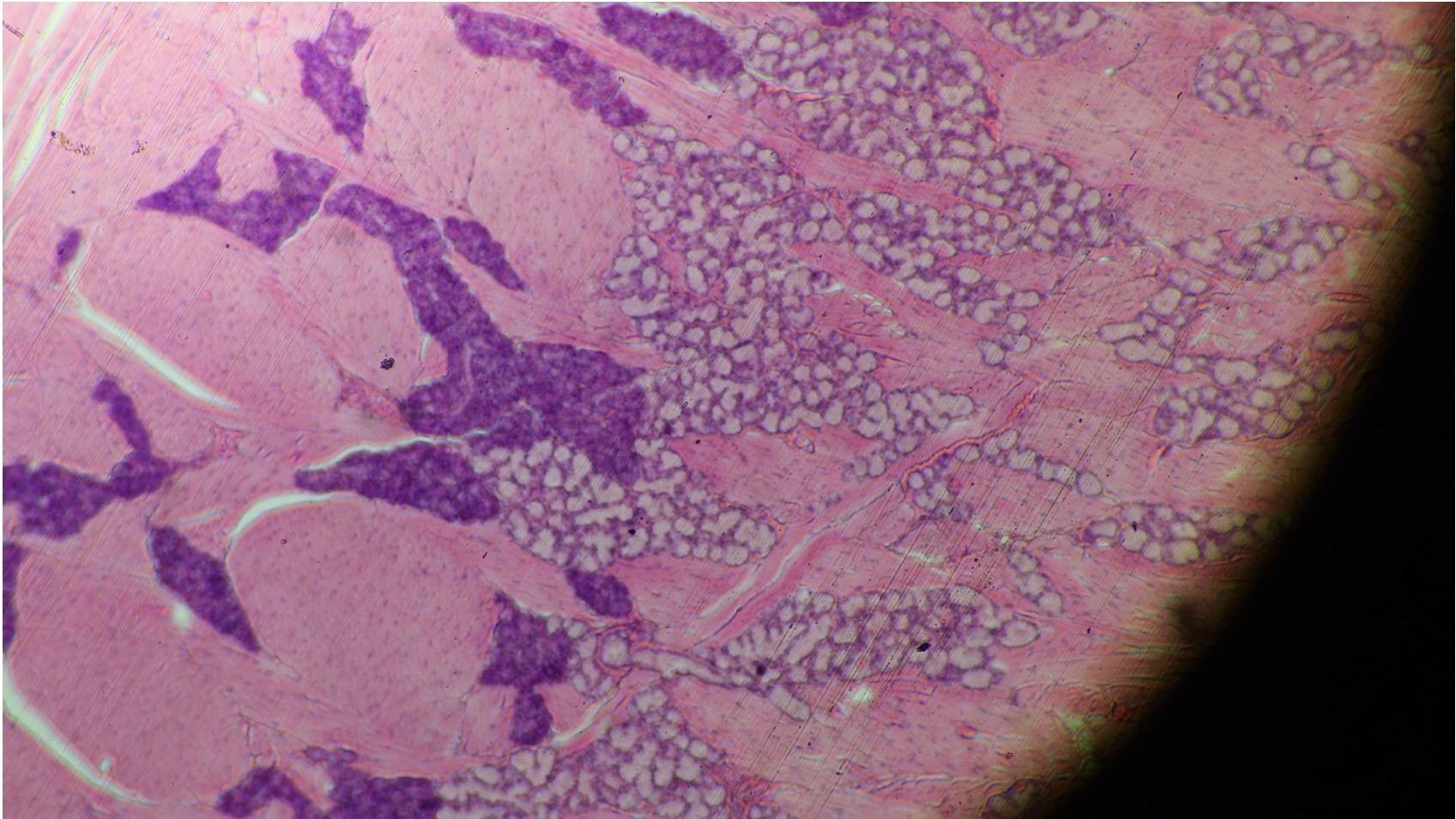

Mucous and serous glands

